Origin of tract

Fig. 3a



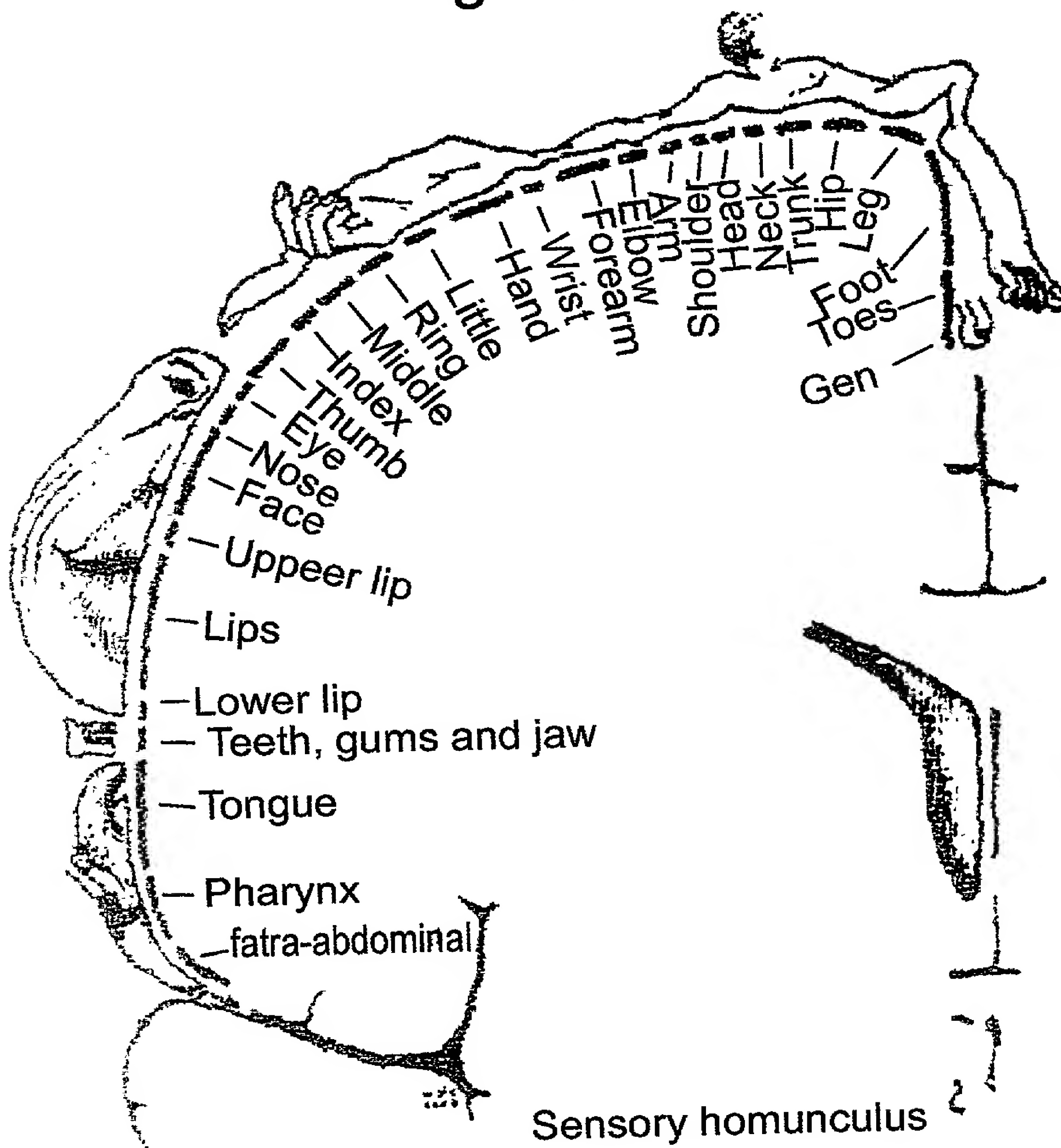

Sensory homunculus

Fig. 3b



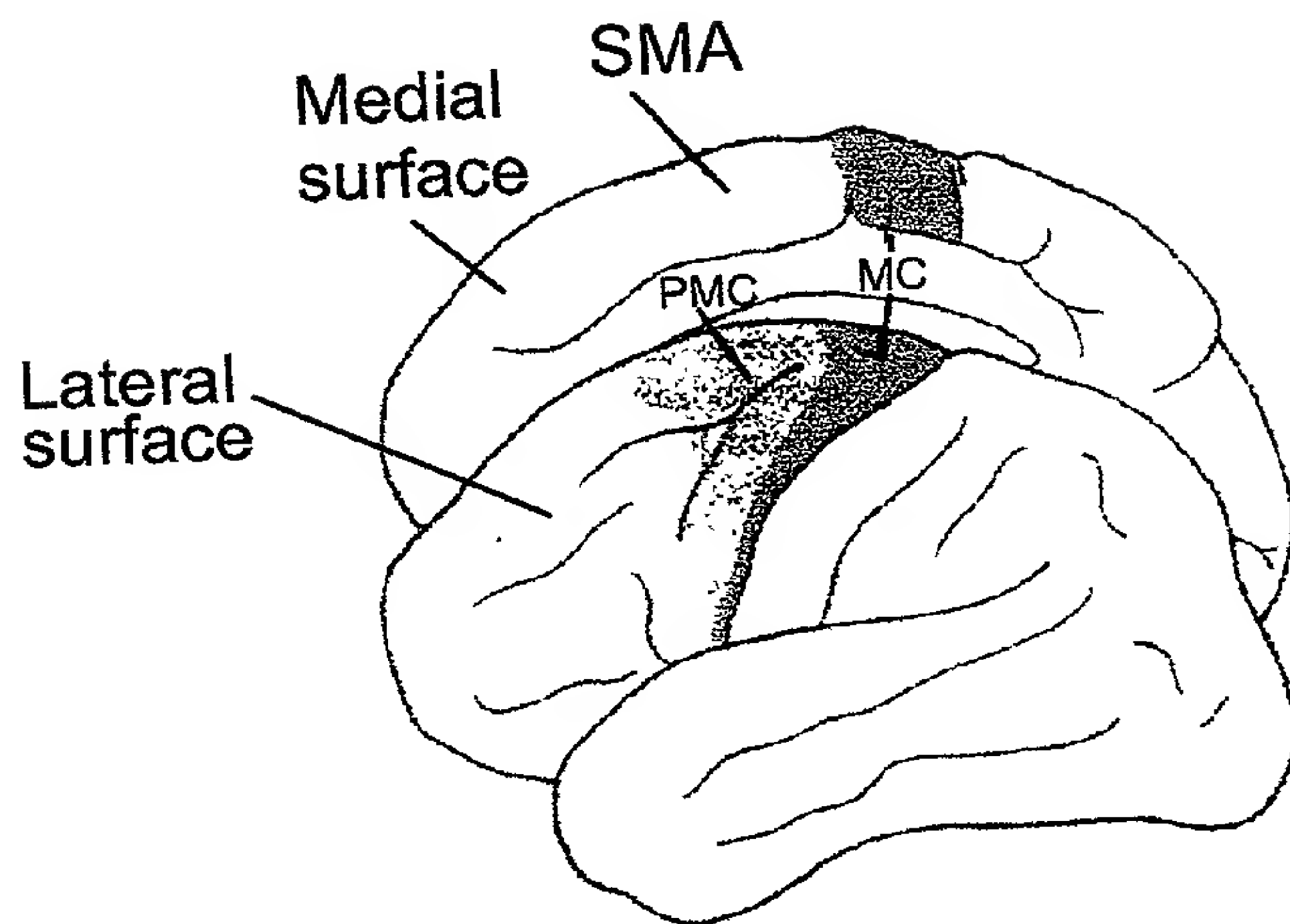

Origin of corticospinal tract

Fig. 4a



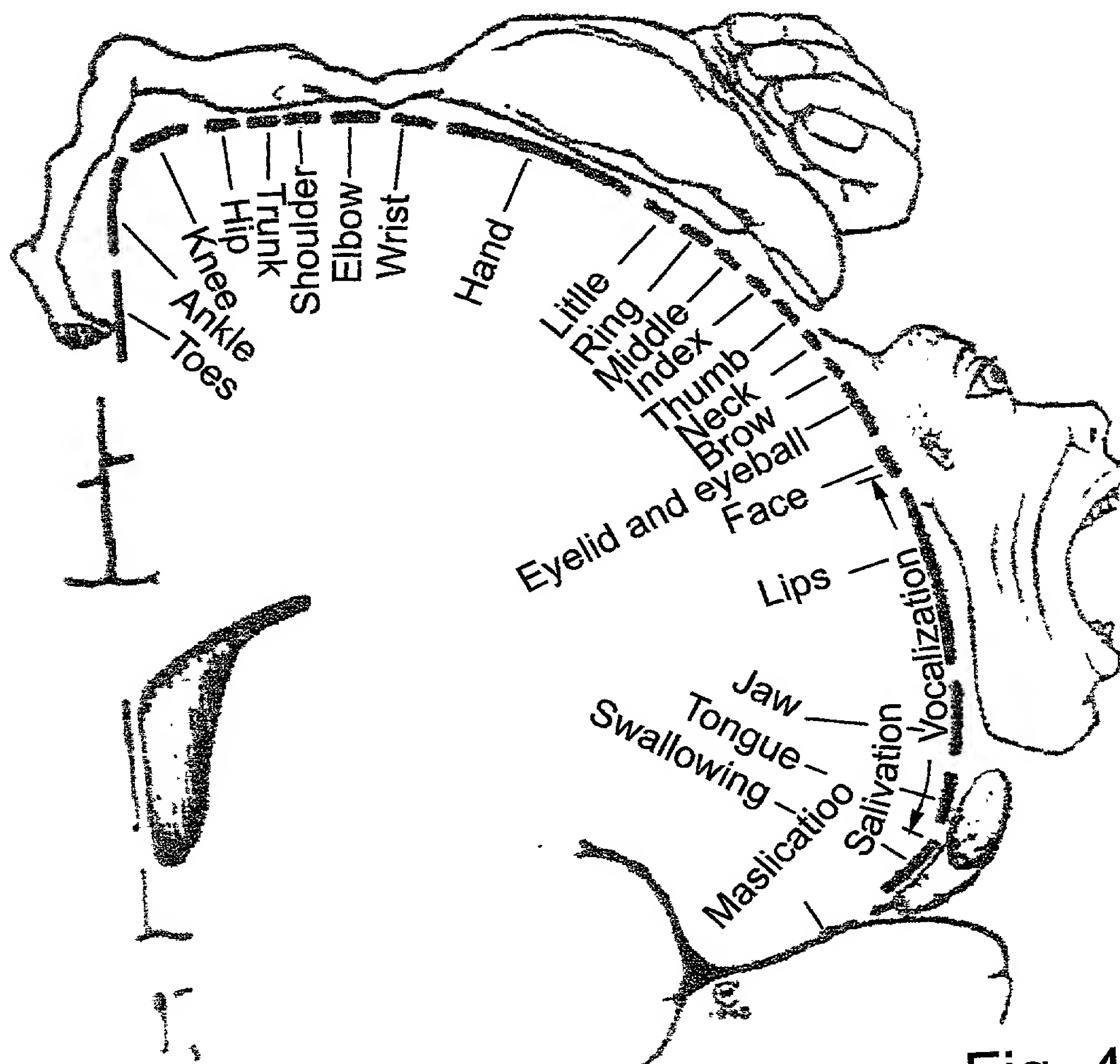

Motor homunculus

Fig. 4b

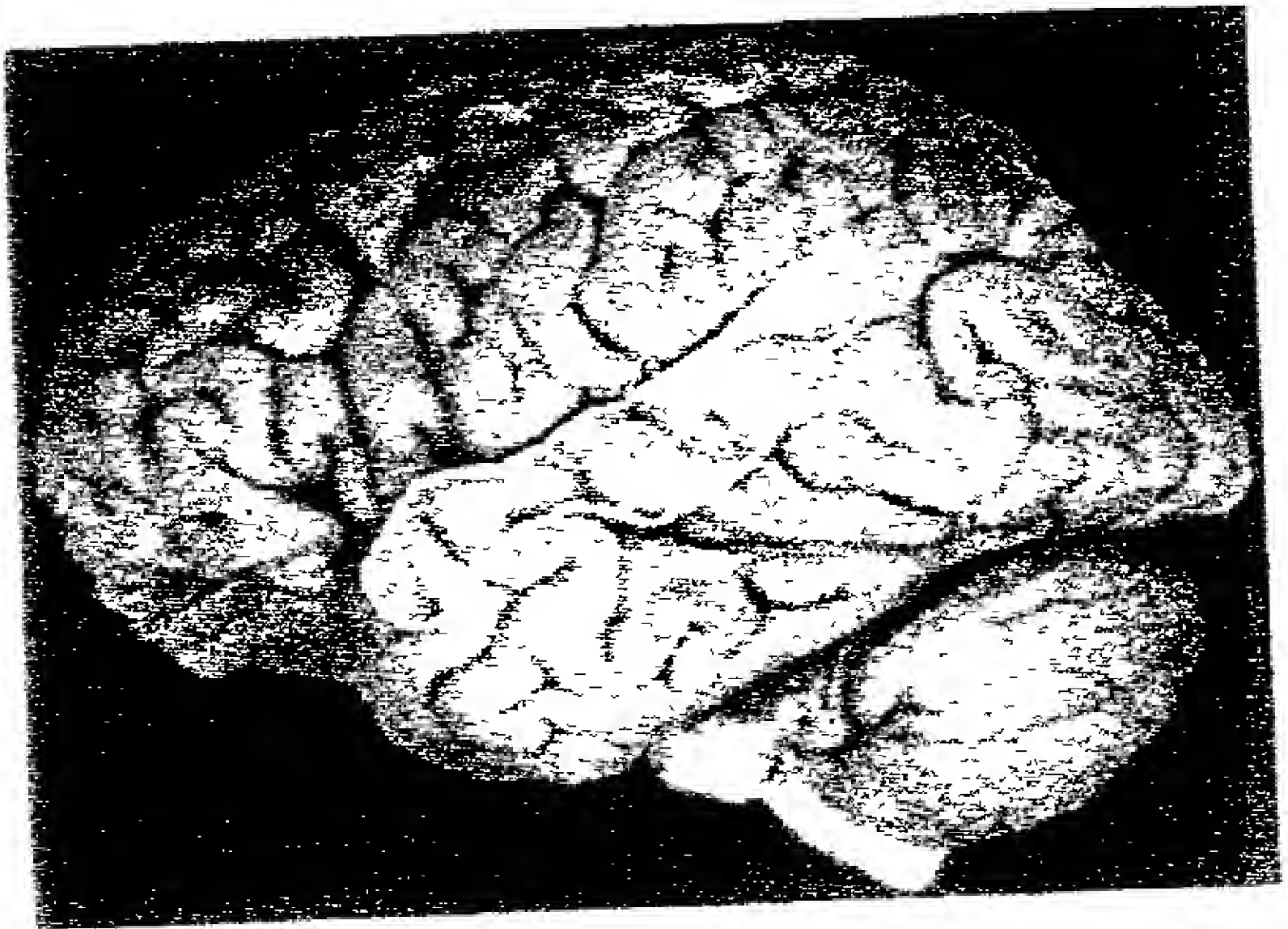

Fig. 5

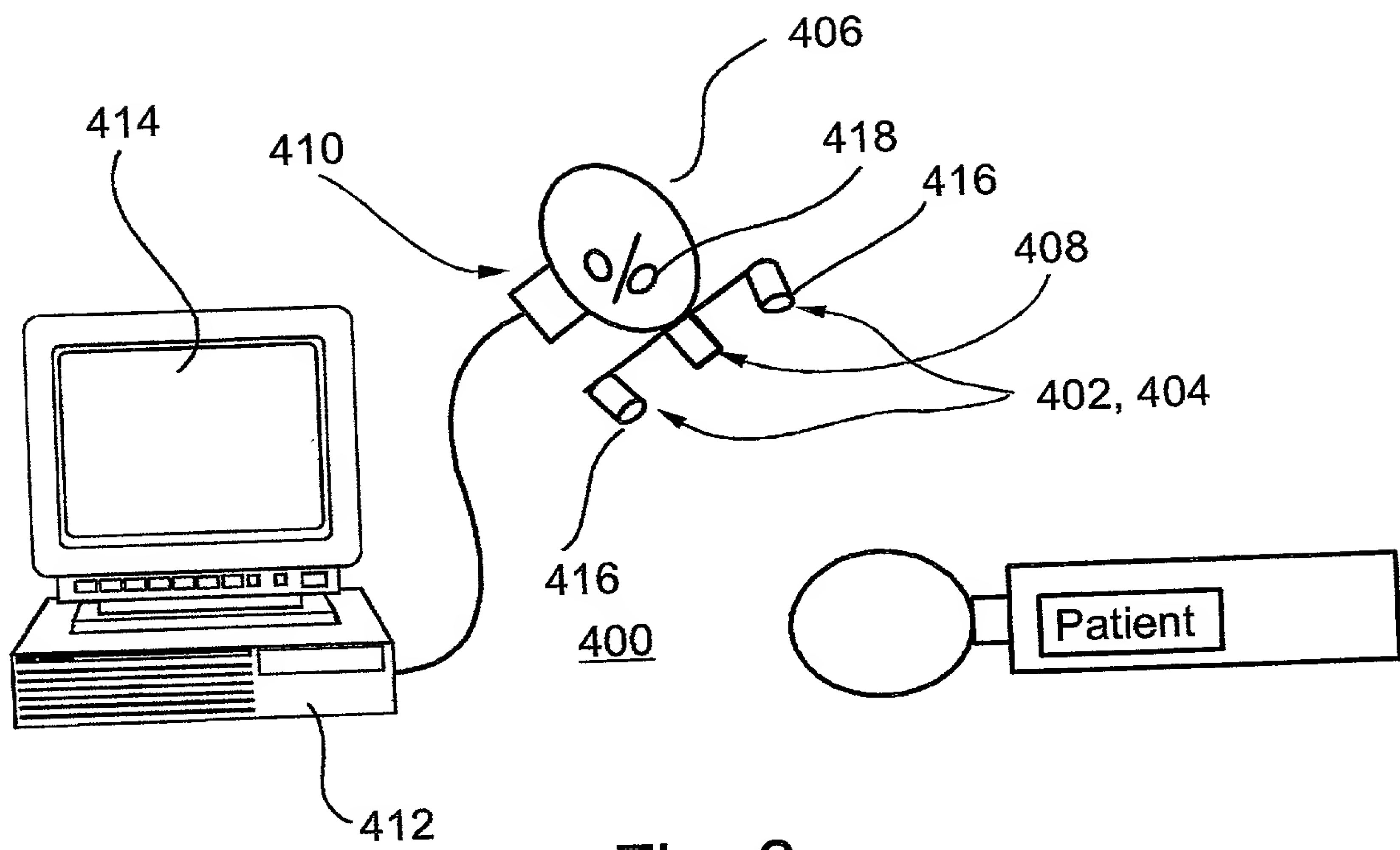

Fig. 6

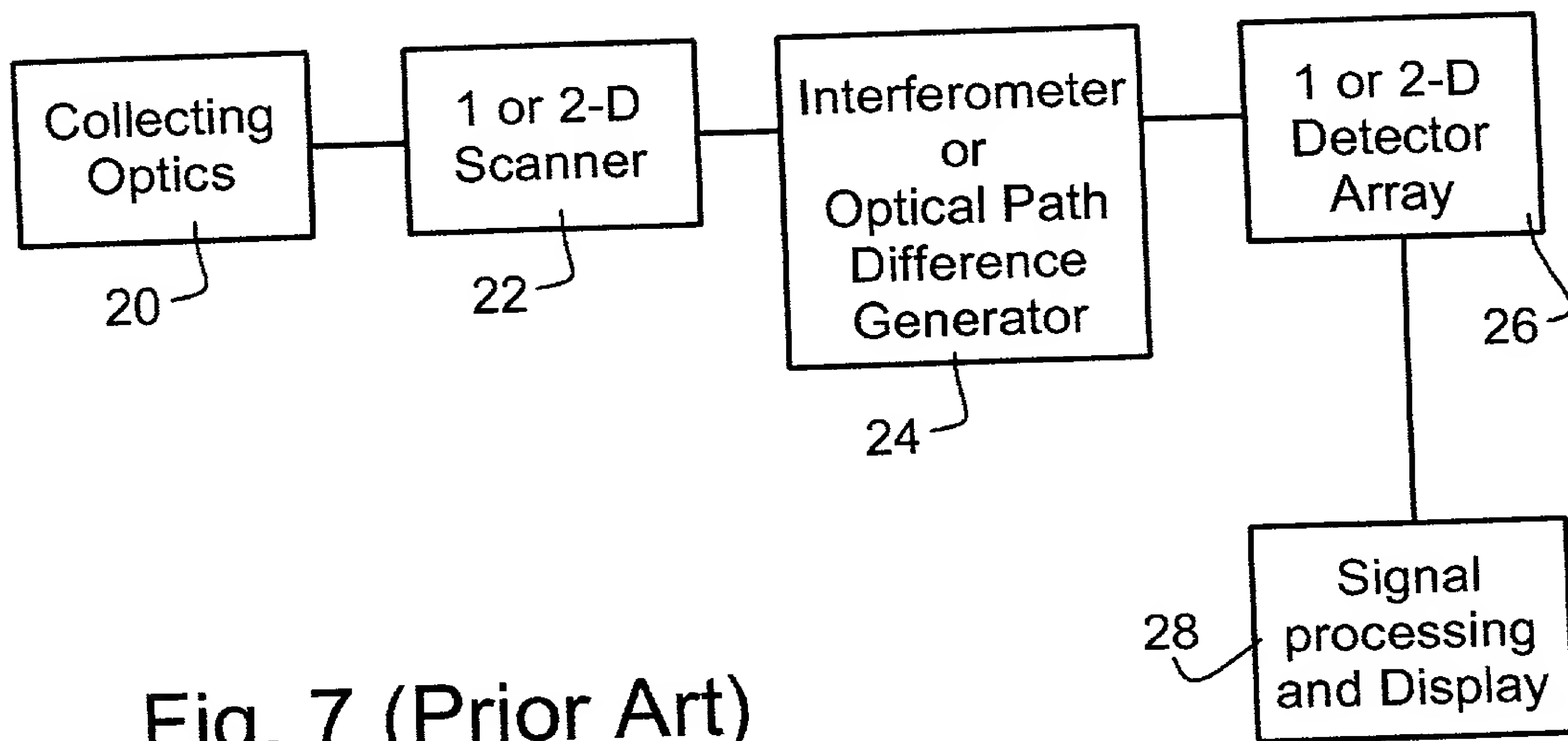

Fig. 7 (Prior Art)

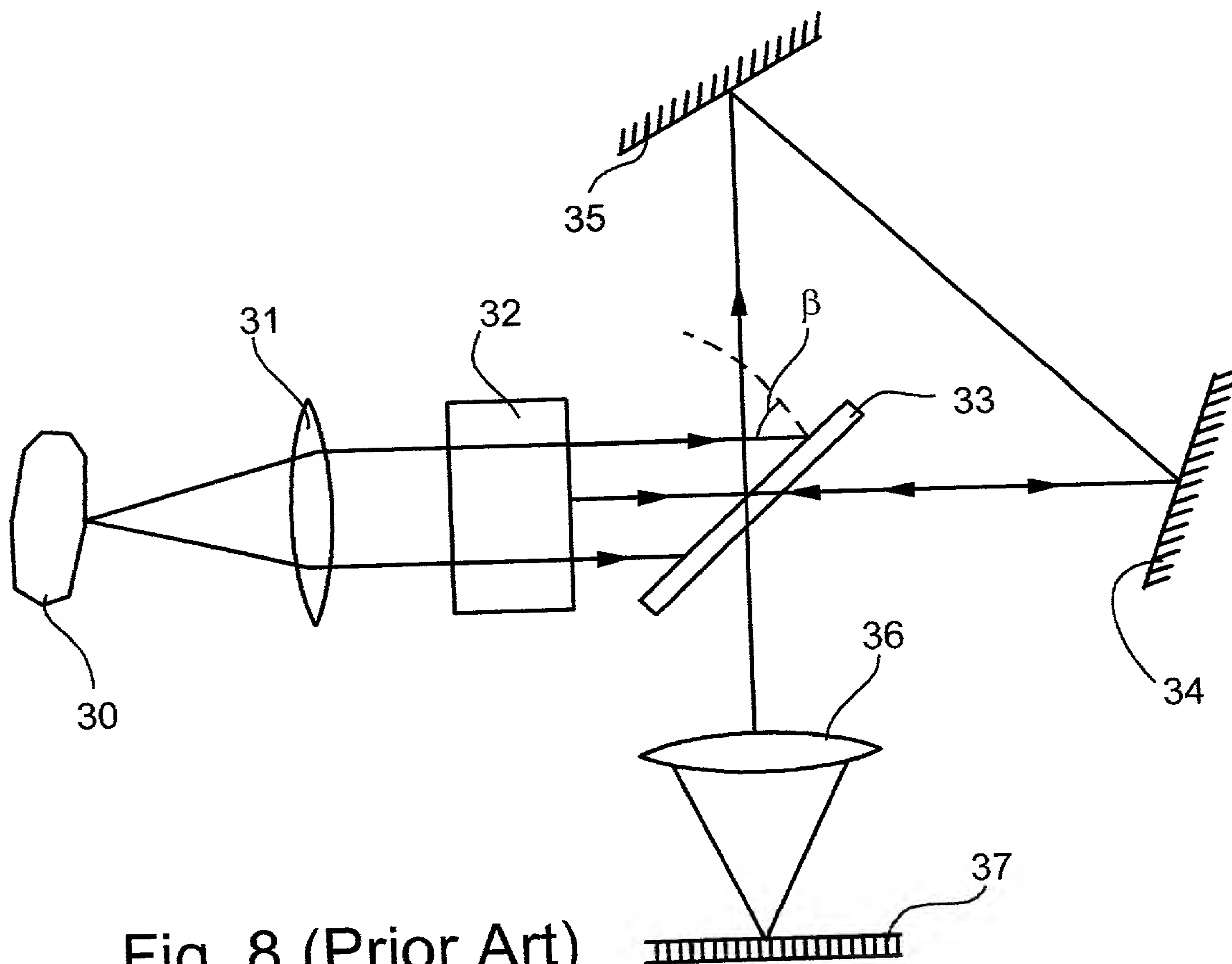

Fig. 8 (Prior Art)

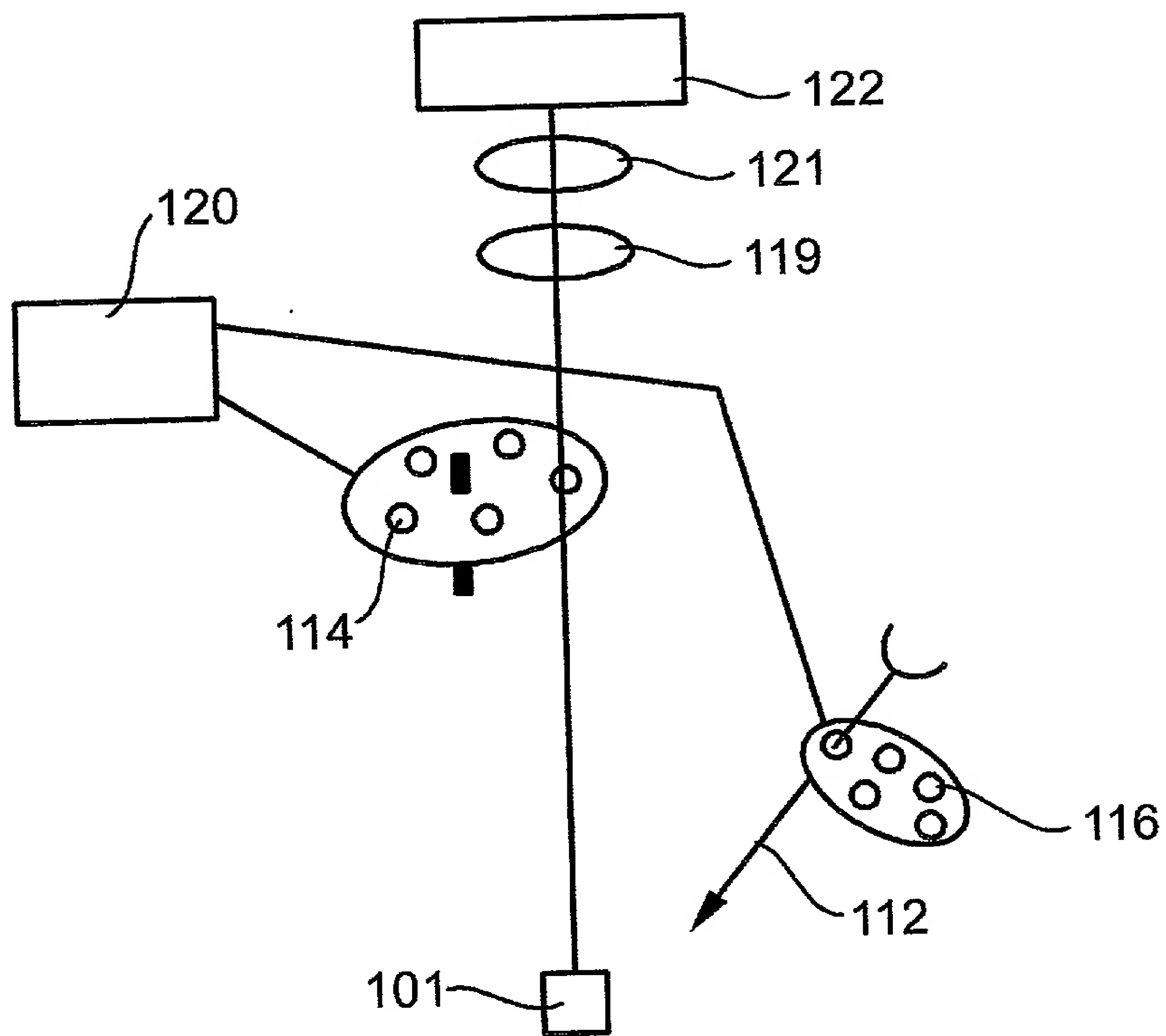

Fig. 9



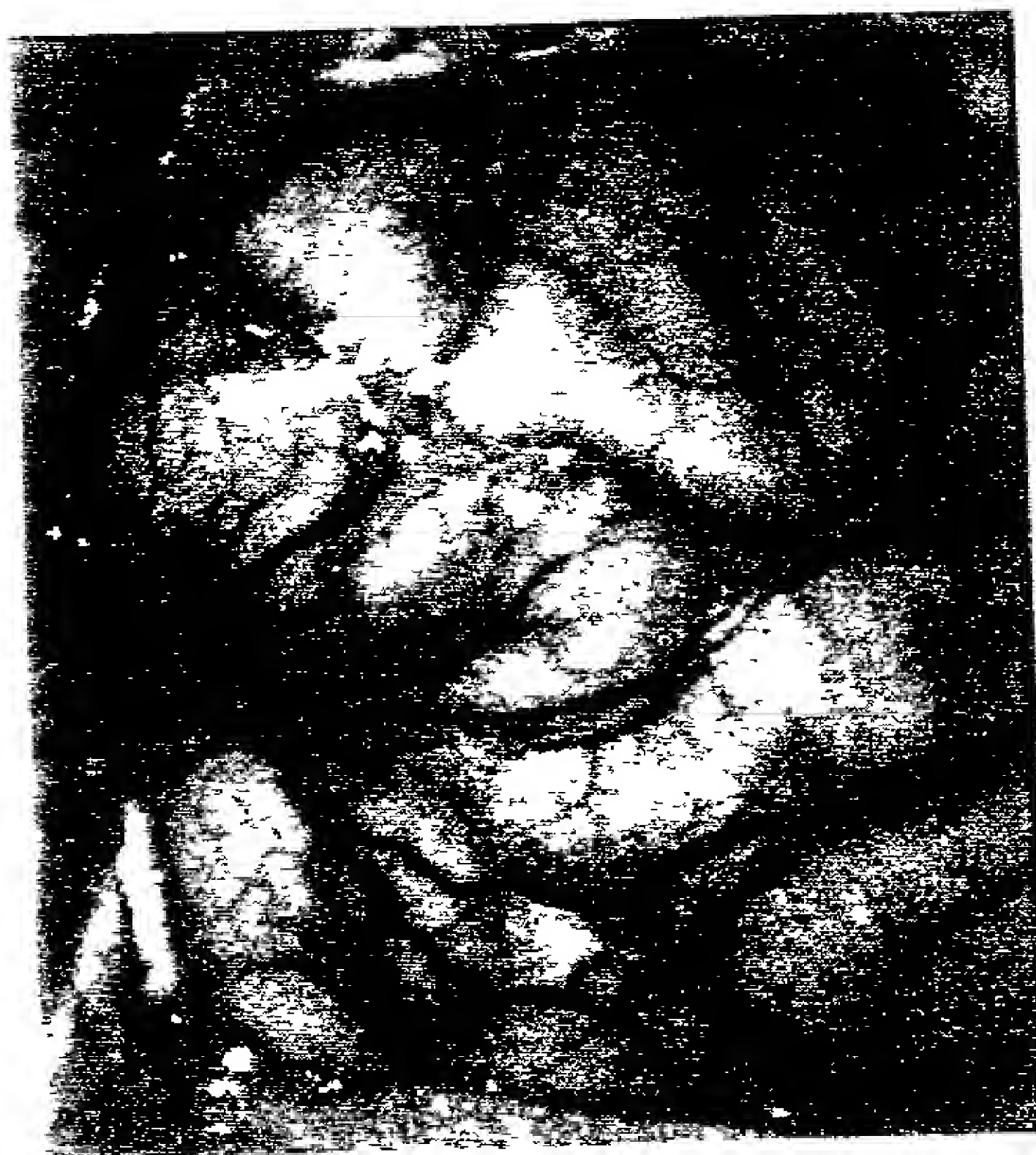

Fig. 10



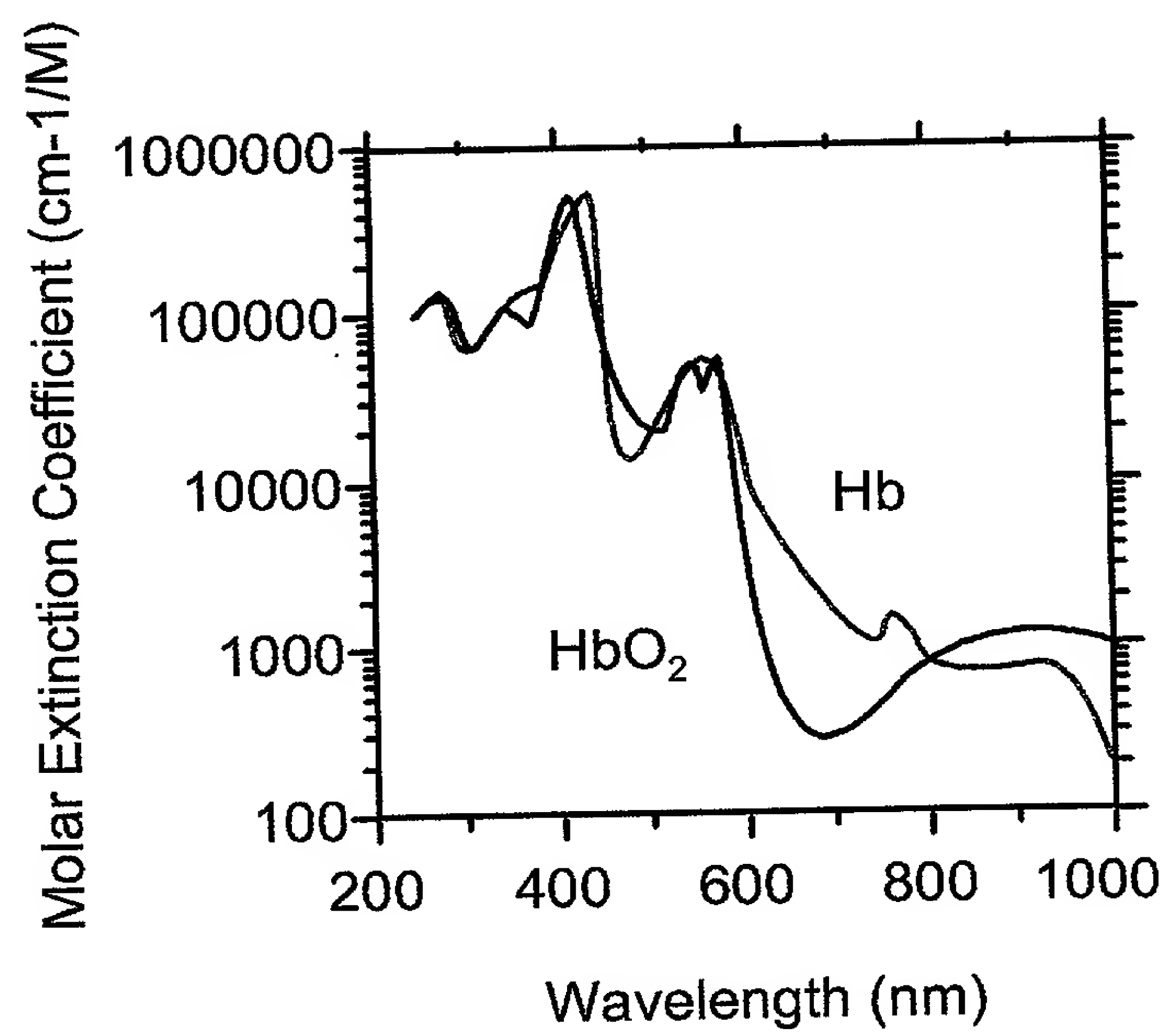

Fig. 11

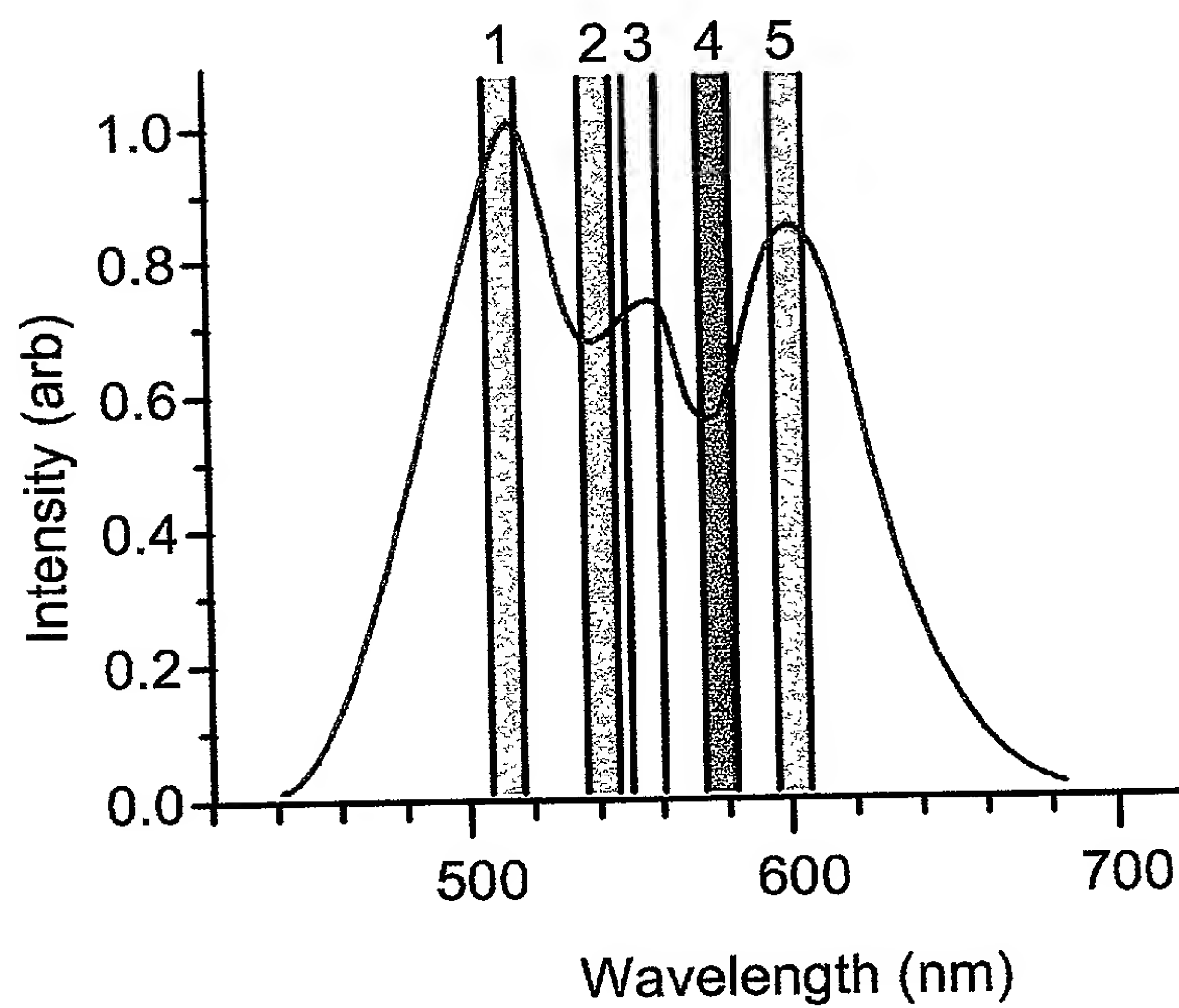

Fig. 12

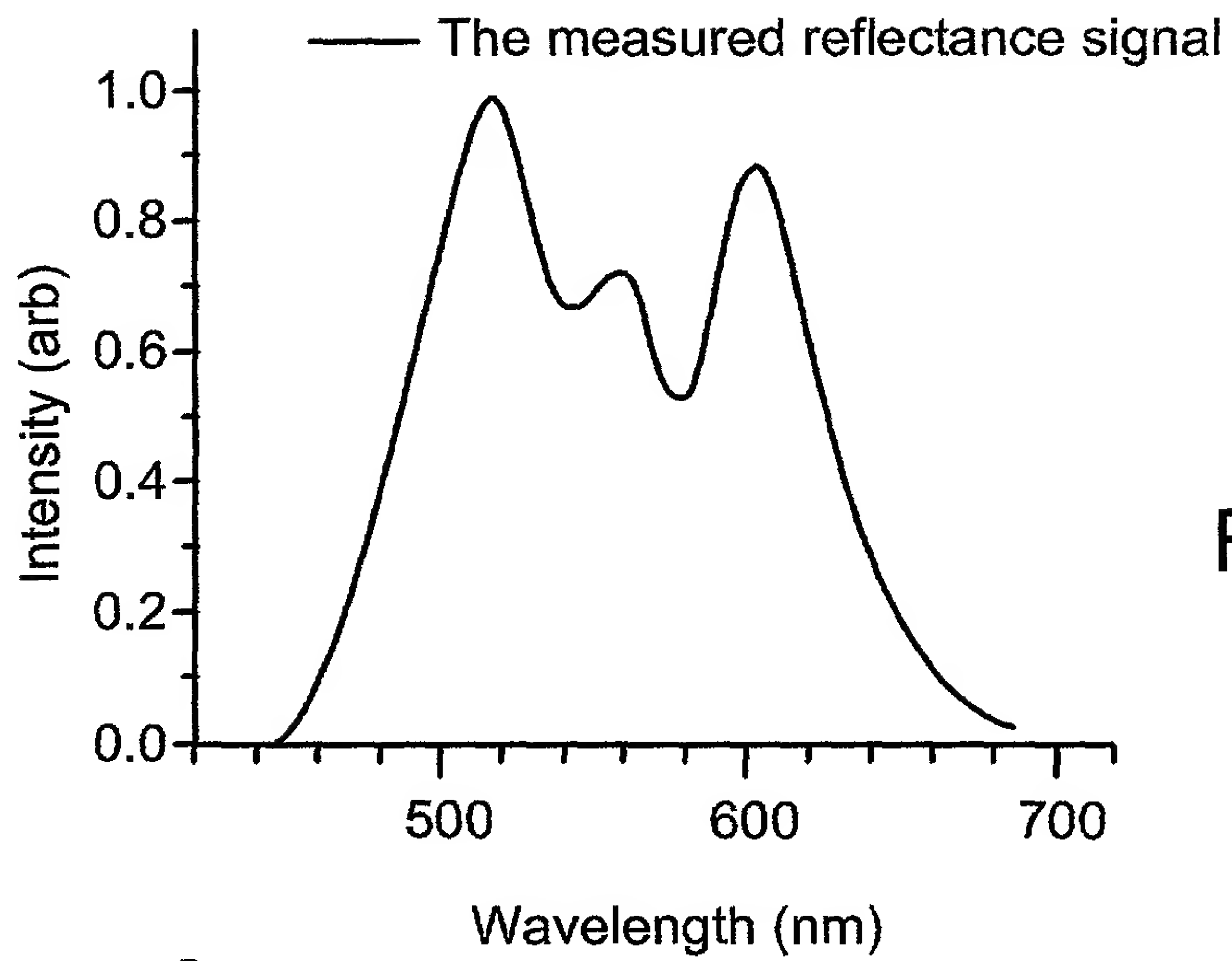

Fig. 13a

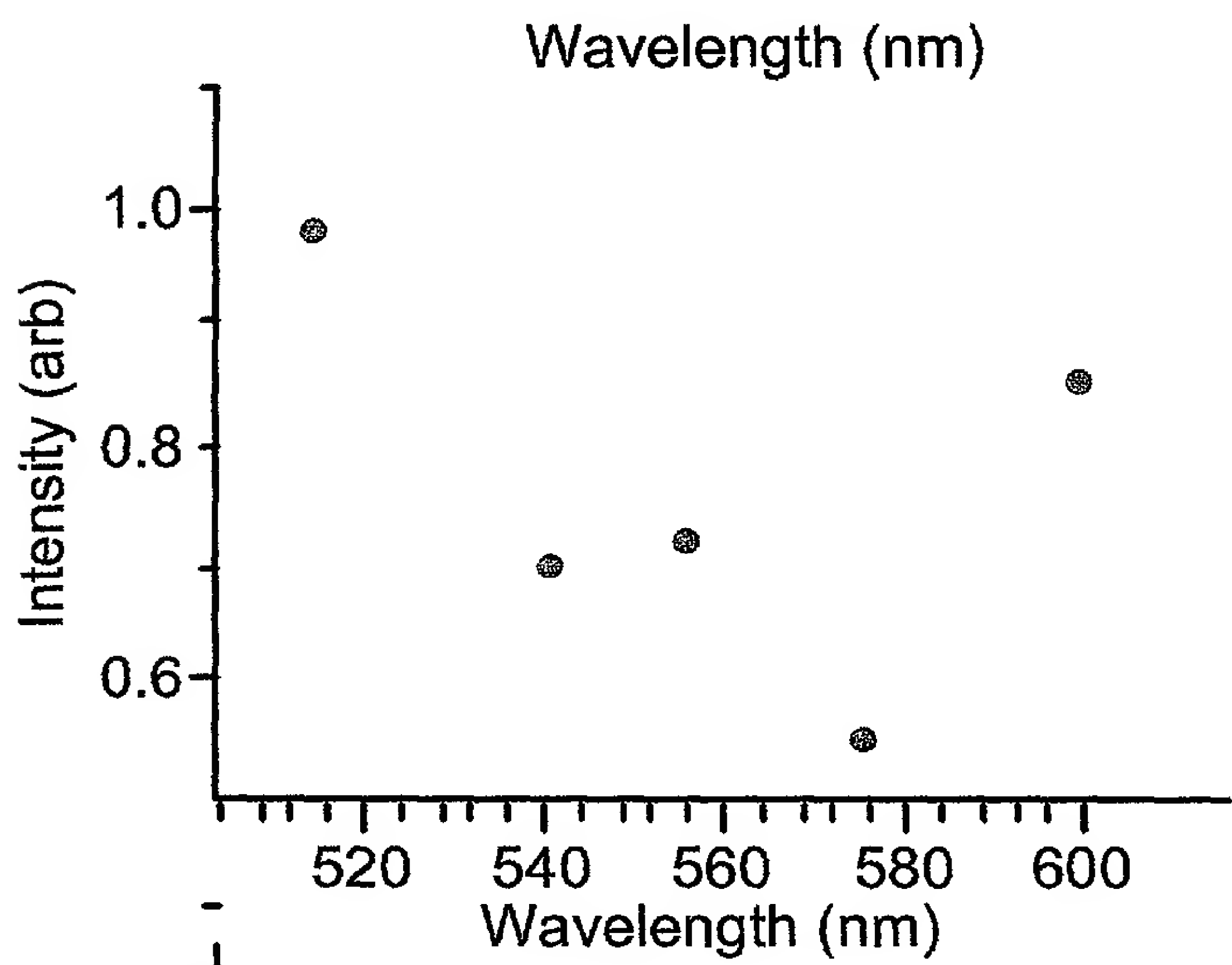

Fig. 13b

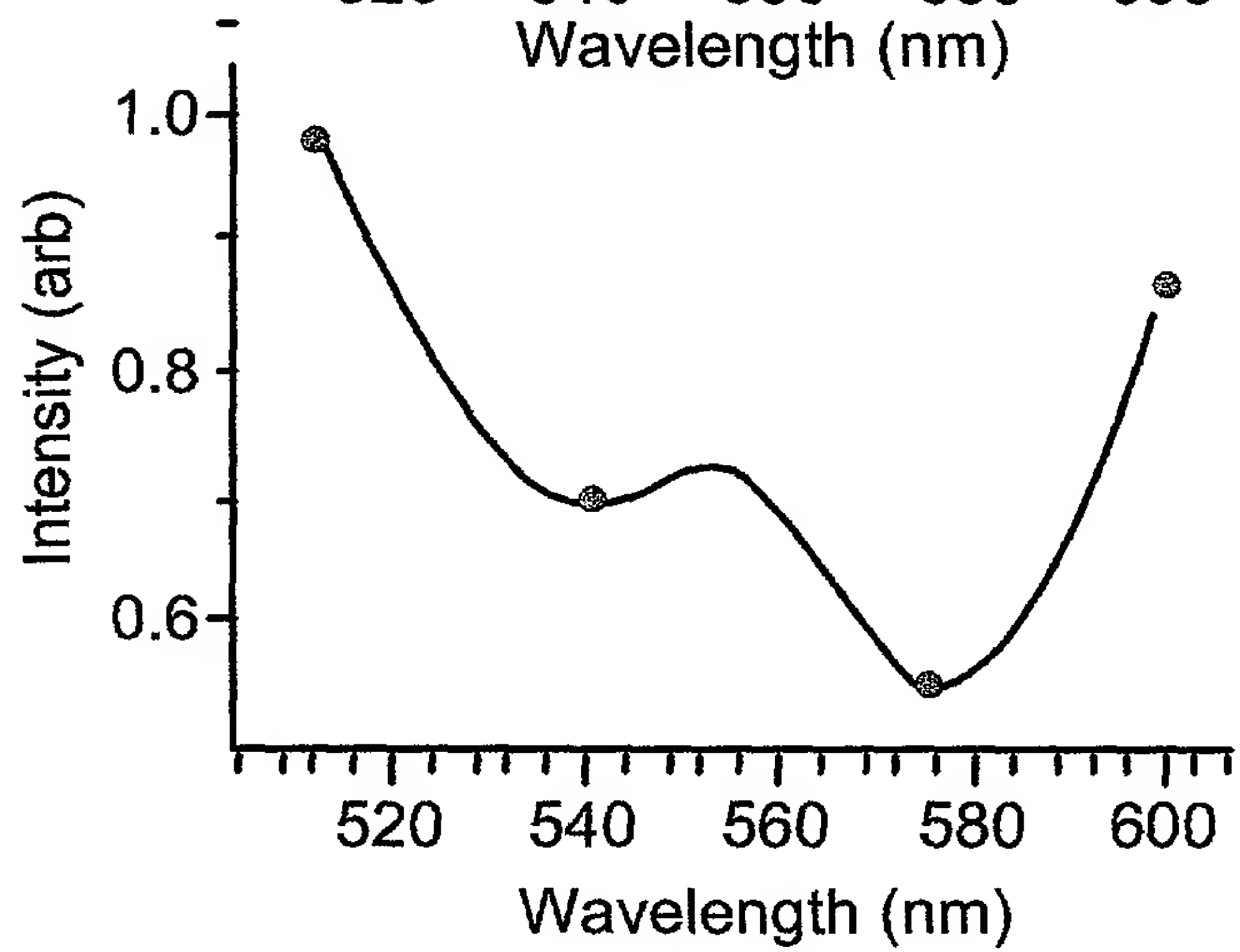

Fig. 13c



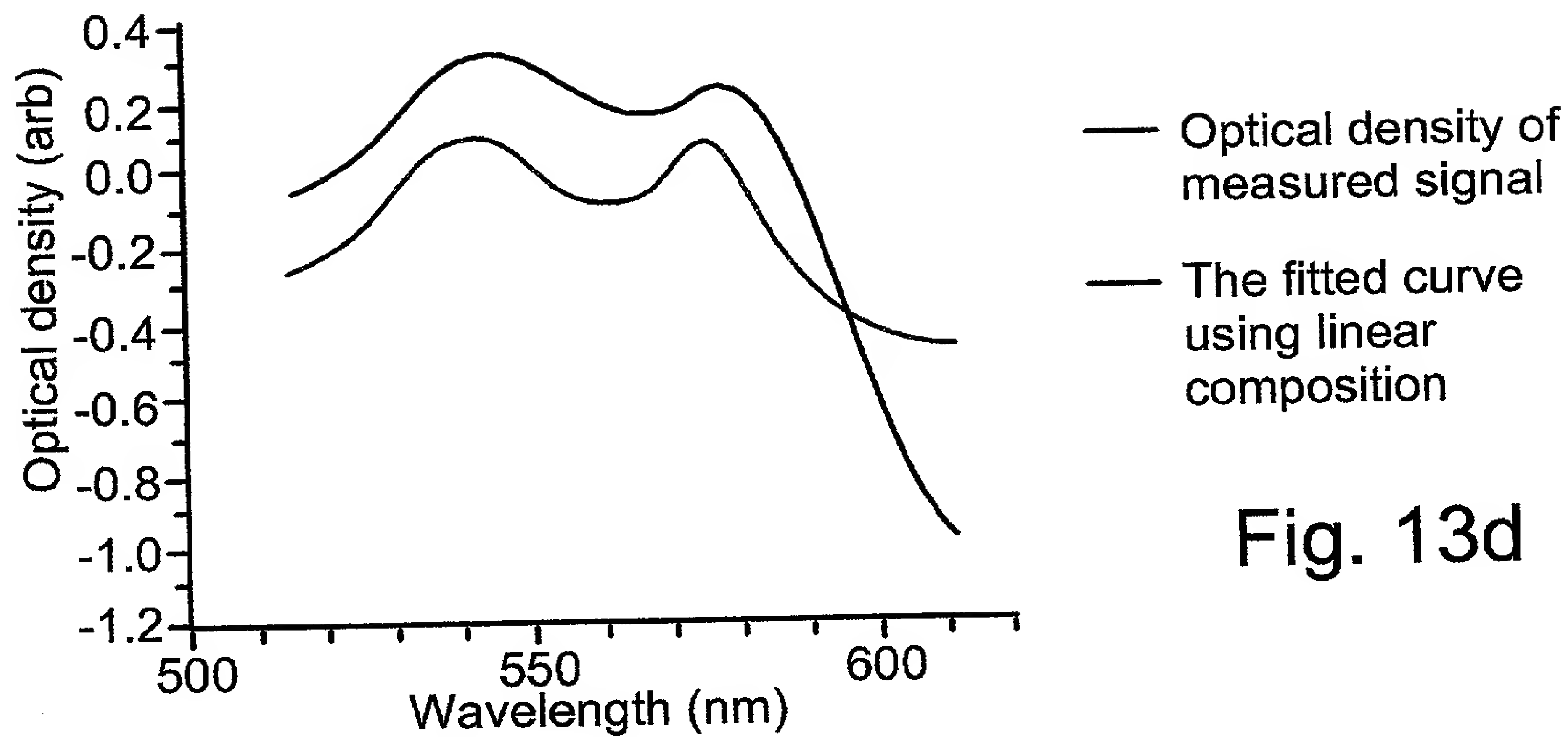

Fig. 13d

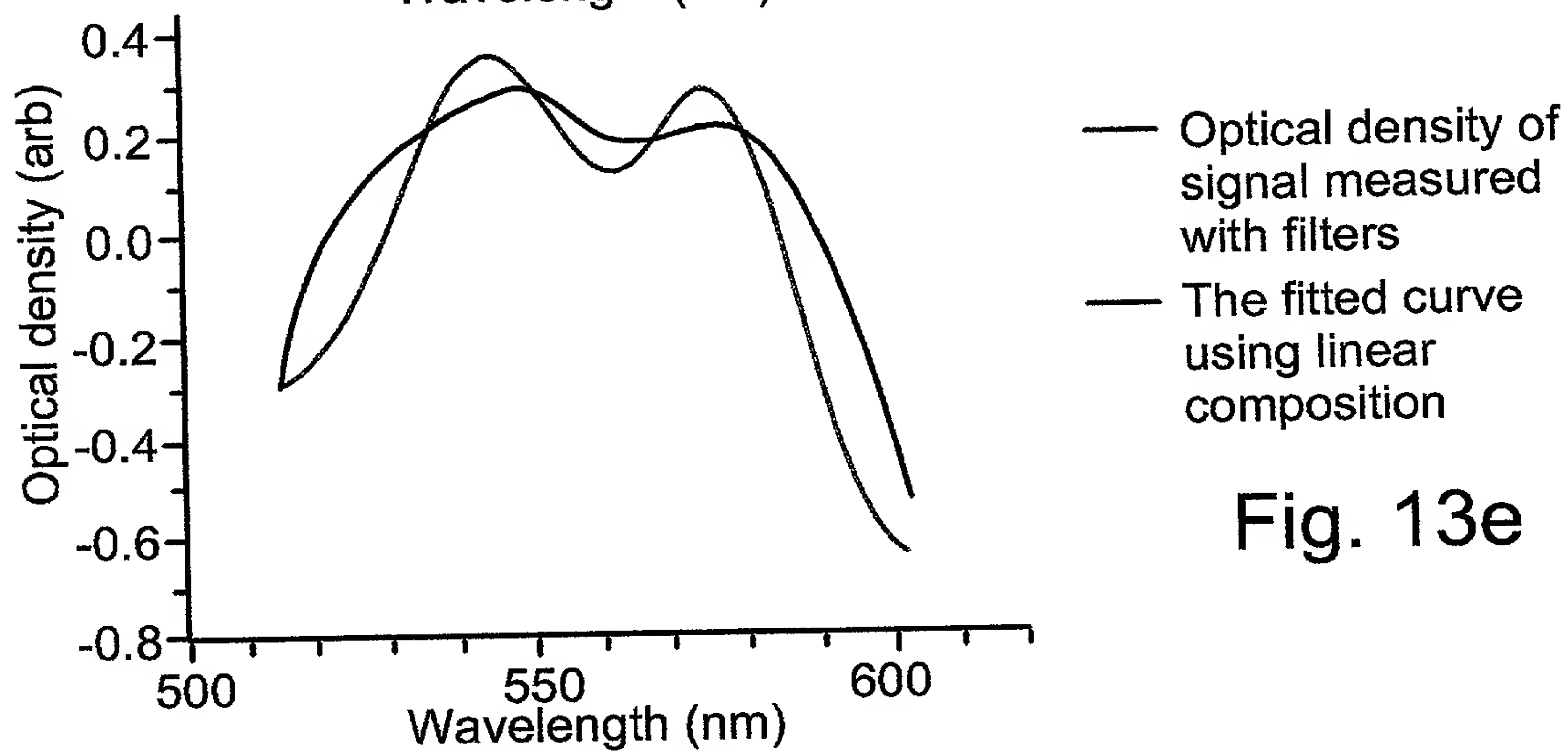

Fig. 13e

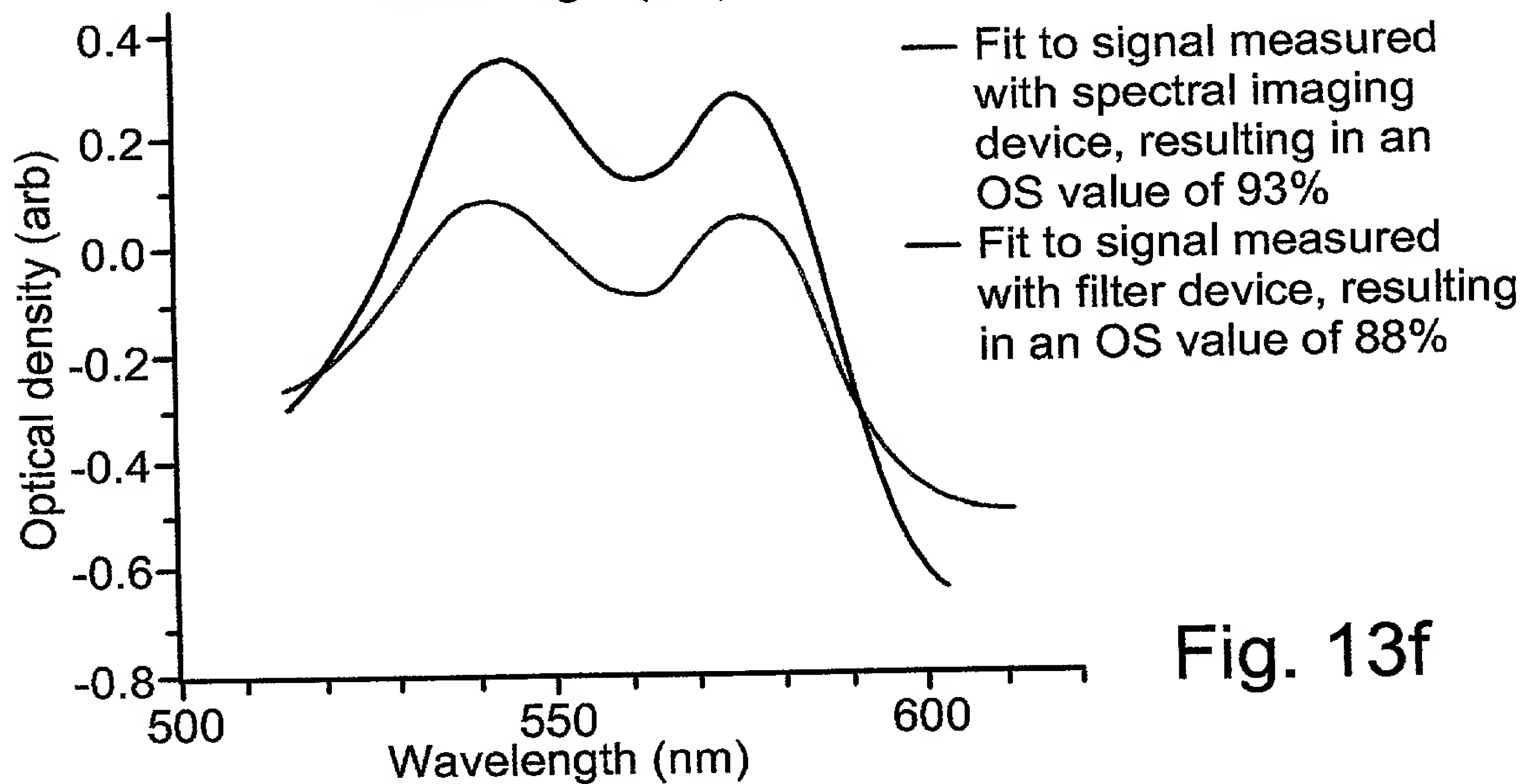

Fig. 13f

Fig. 14



Fig. 15



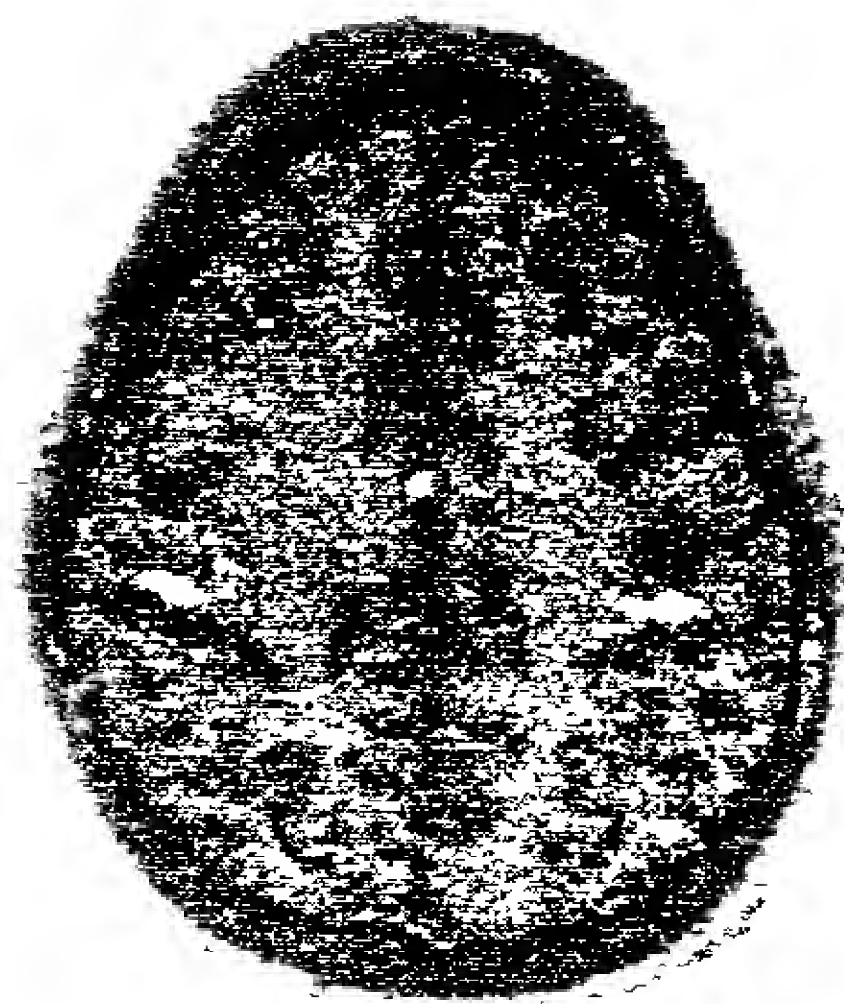

Fig. 16

Fig. 17



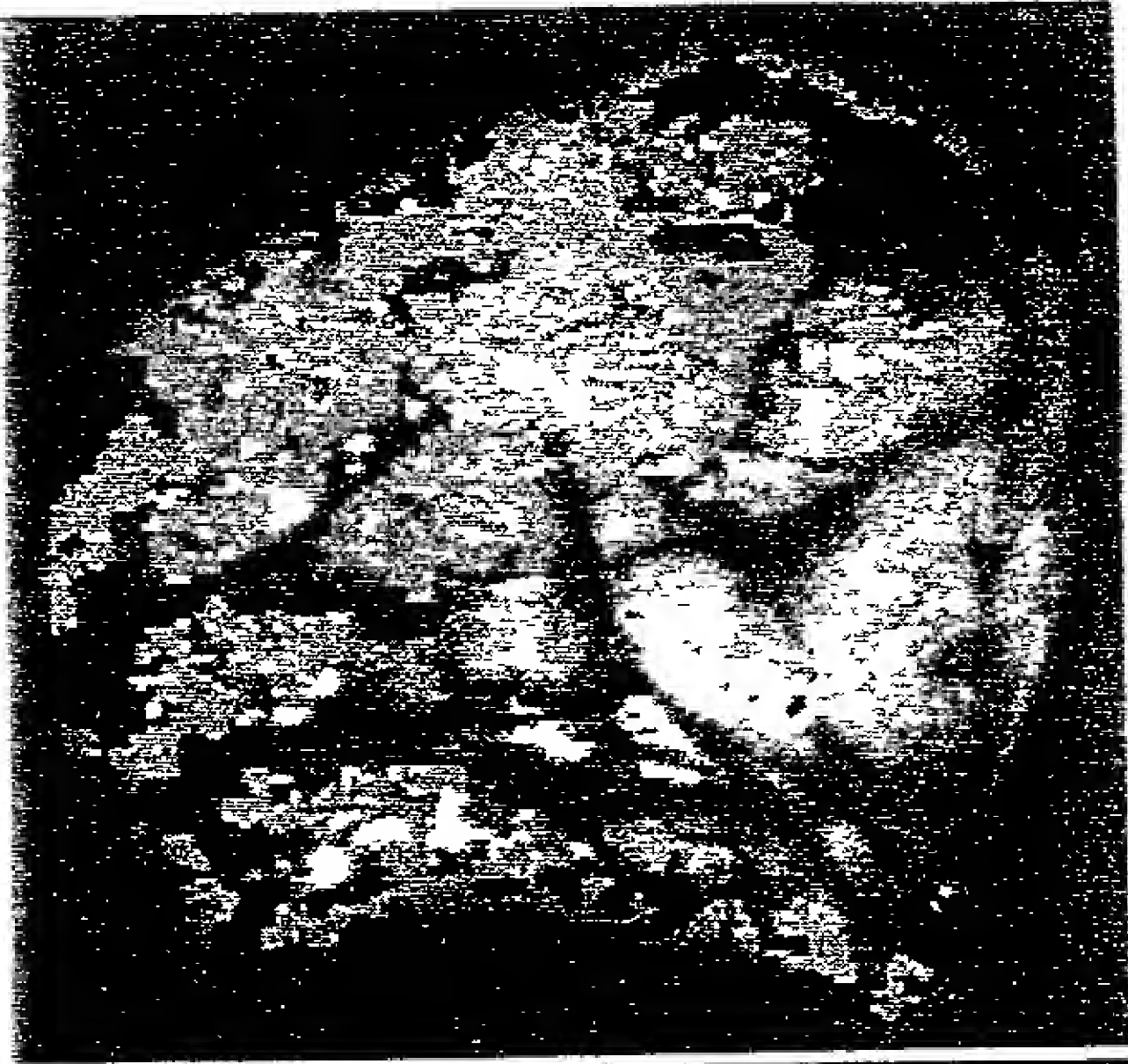

Fig. 18

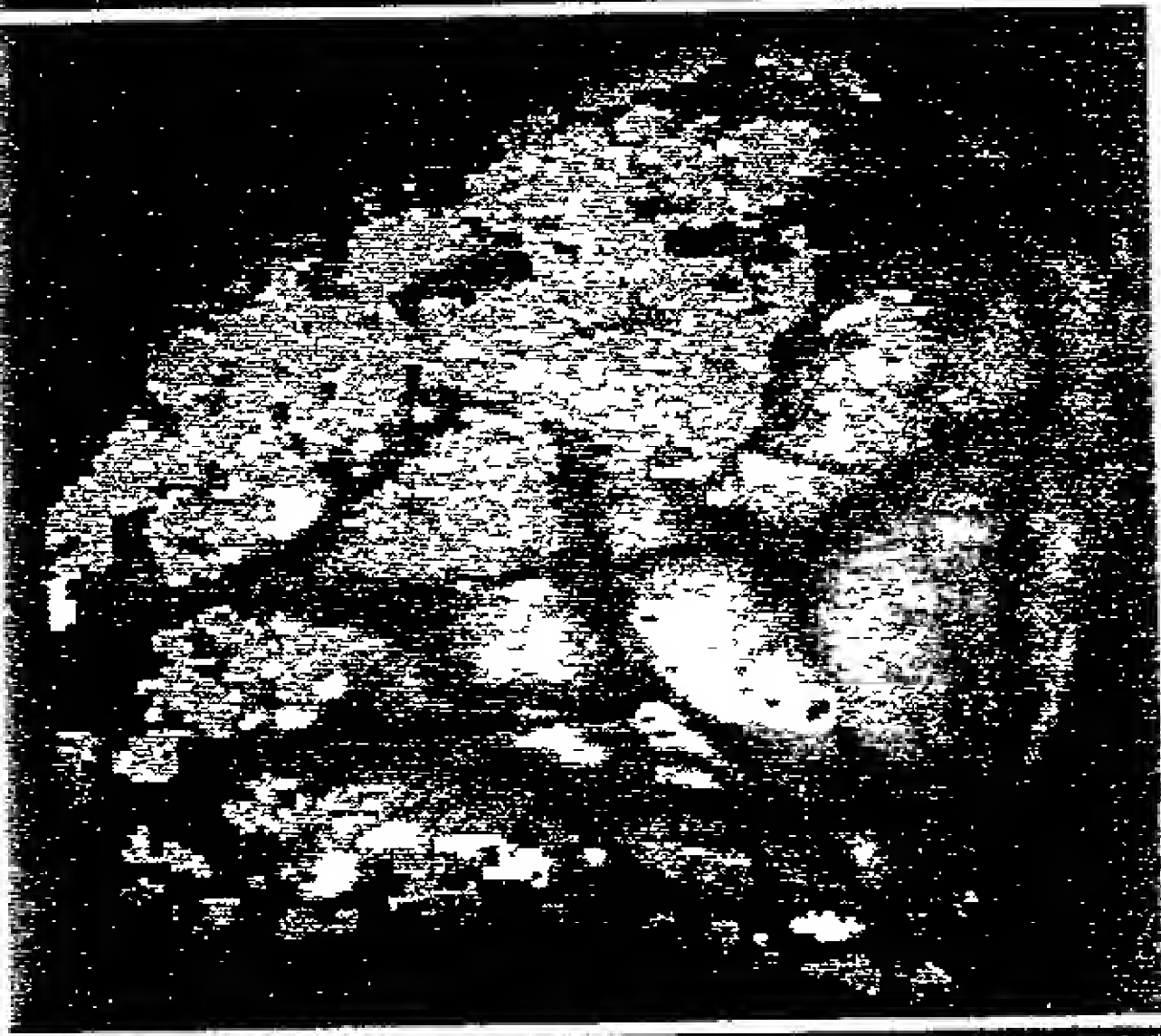

Fig. 19



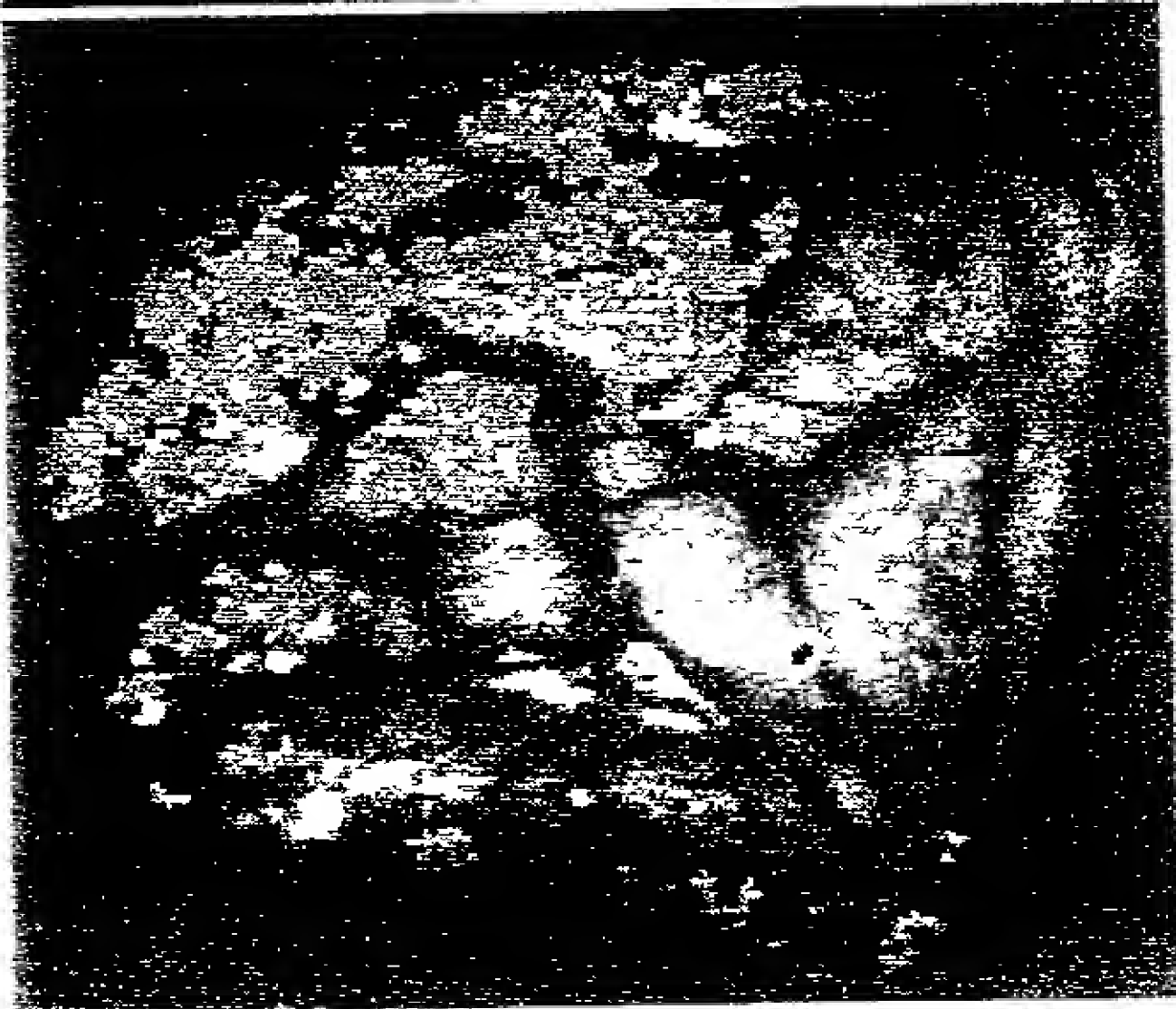

Fig. 20



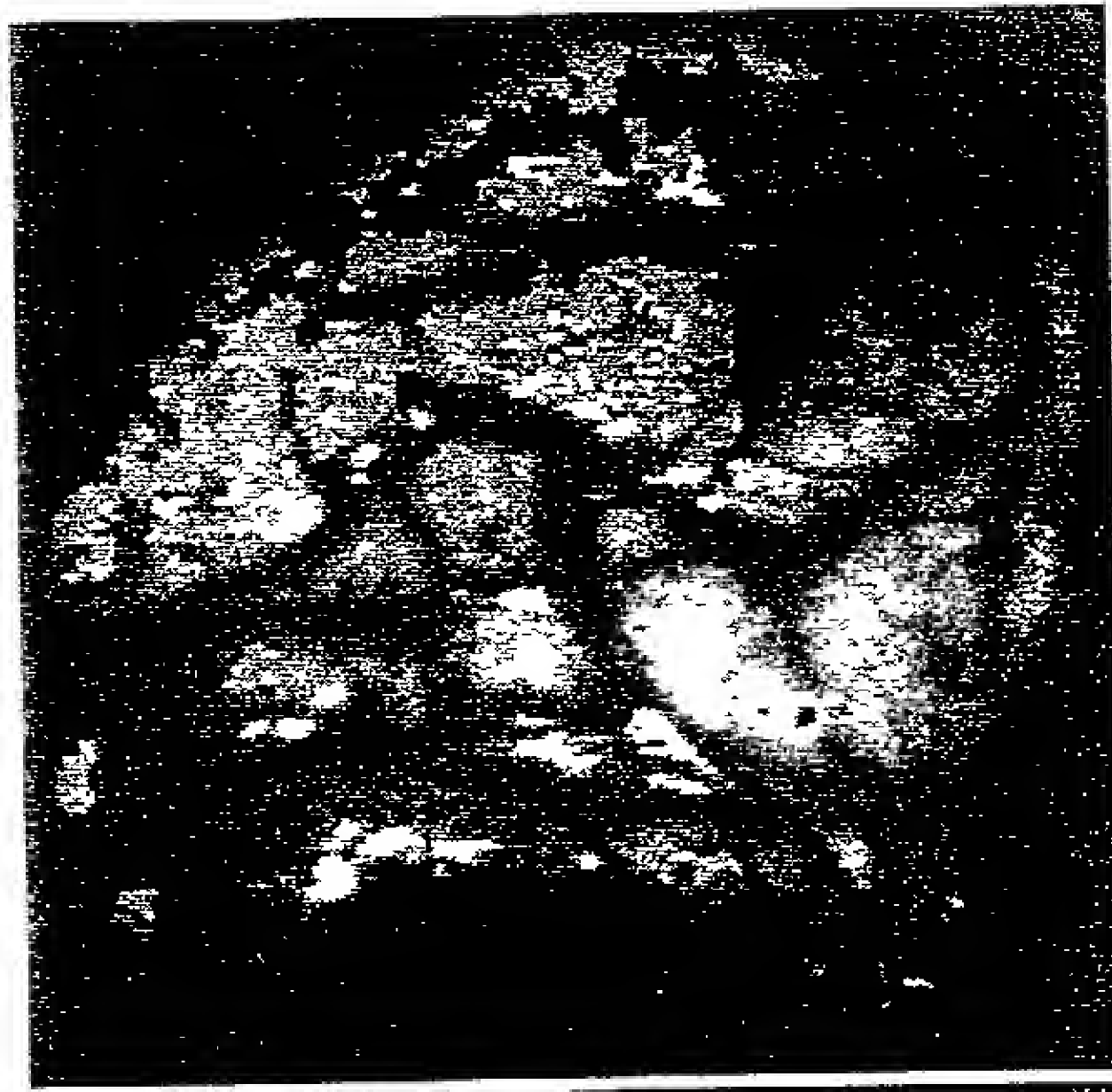

Fig. 21



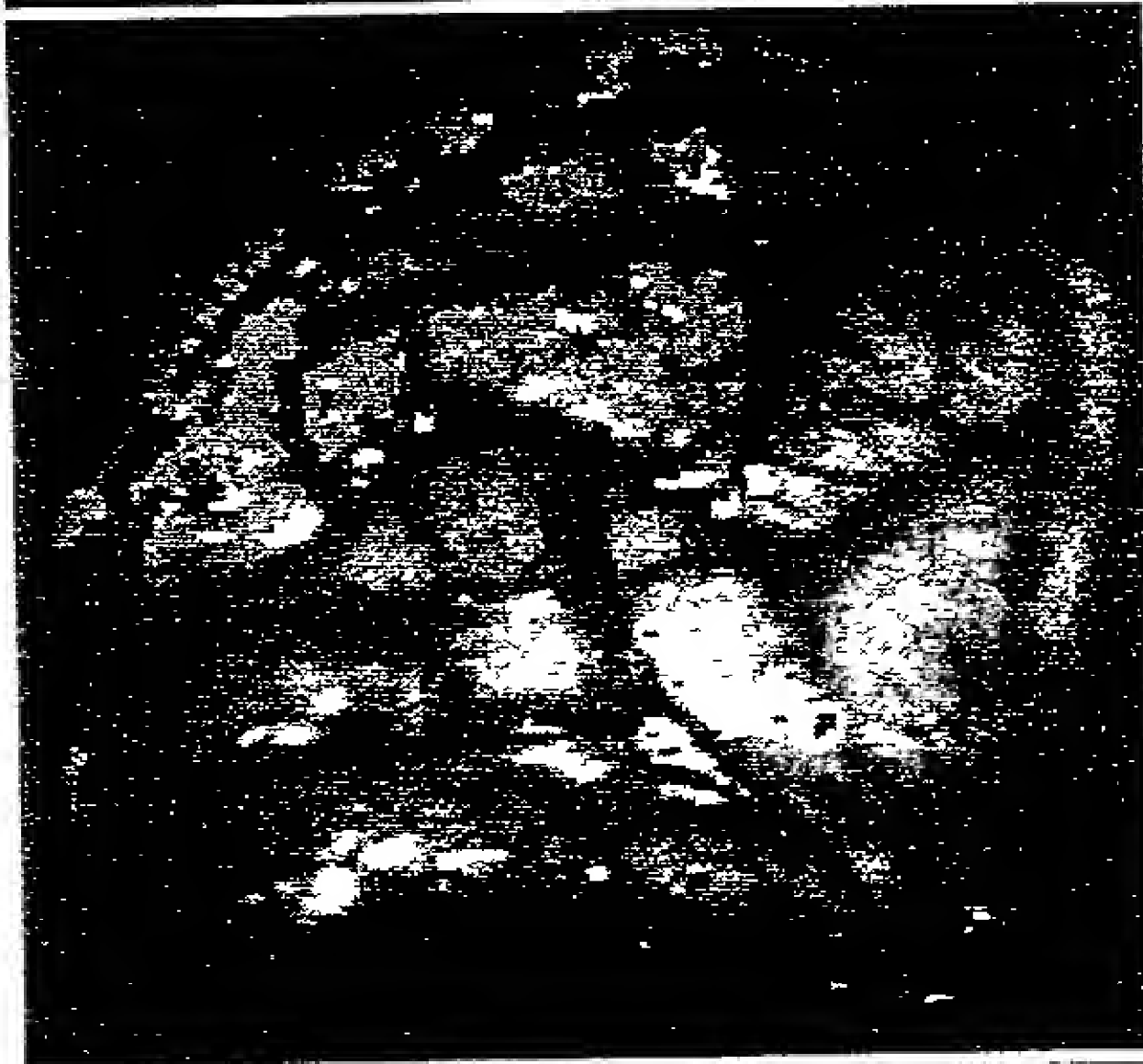

Fig. 22



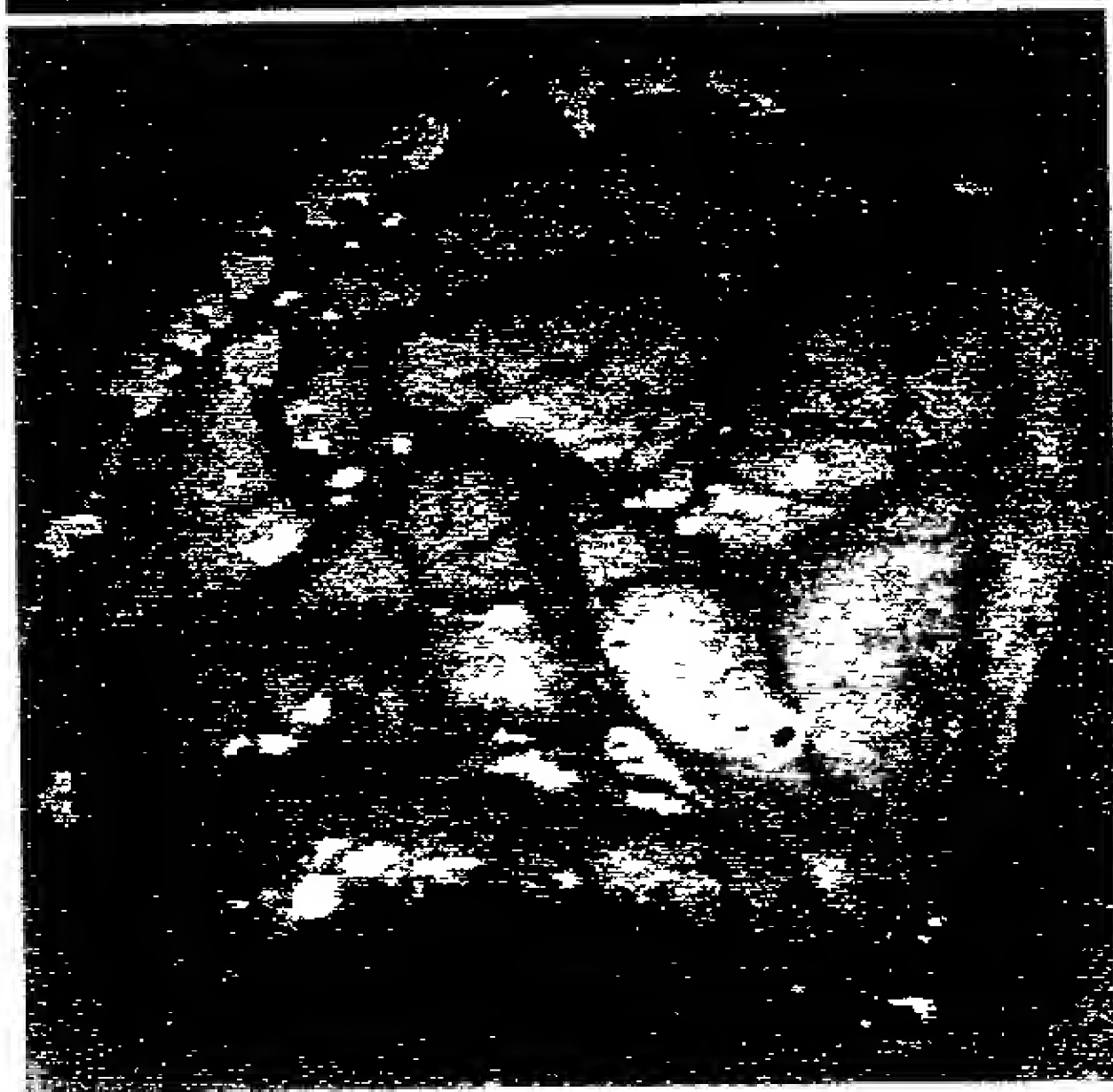

Fig. 23

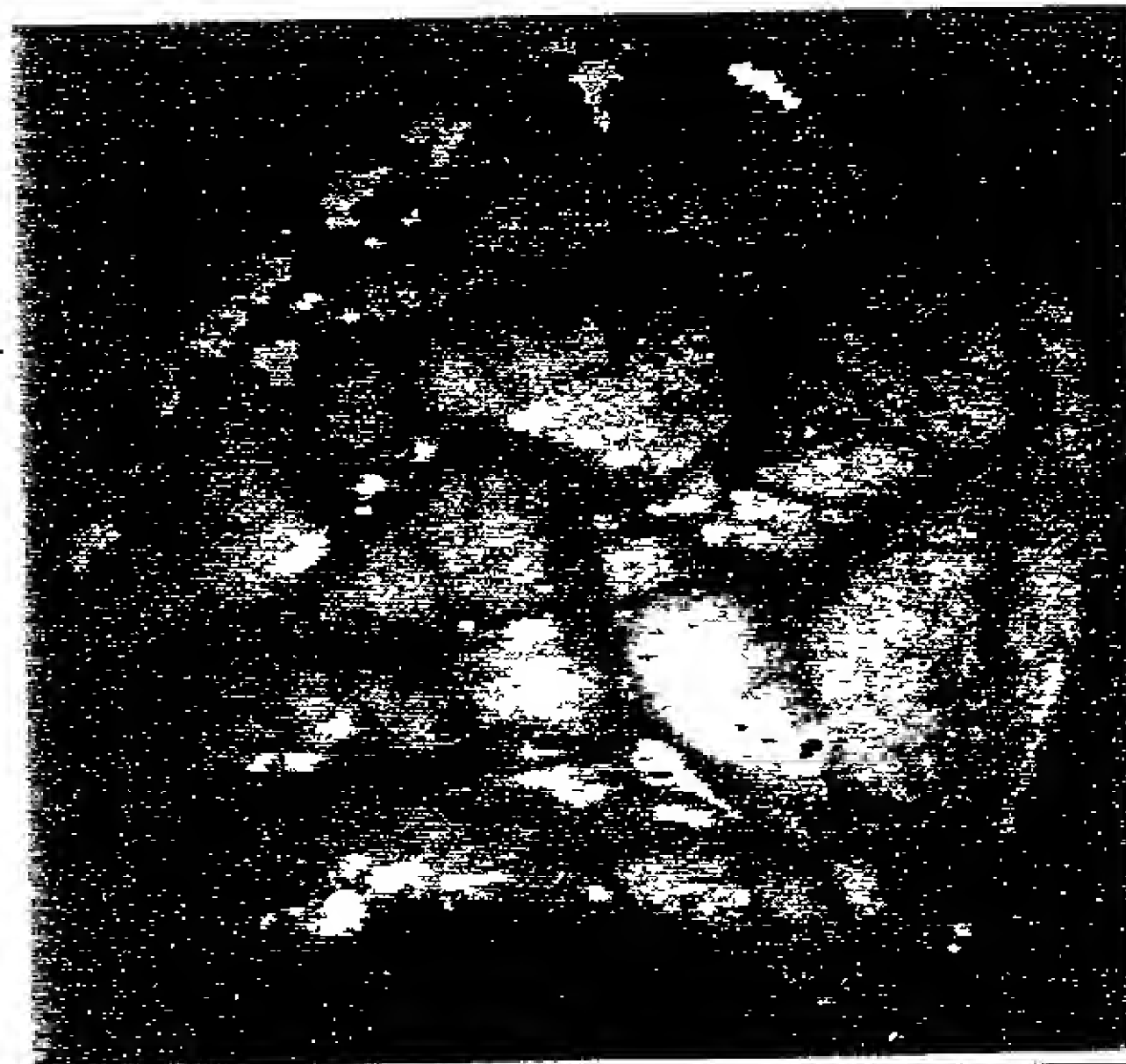

Fig. 24



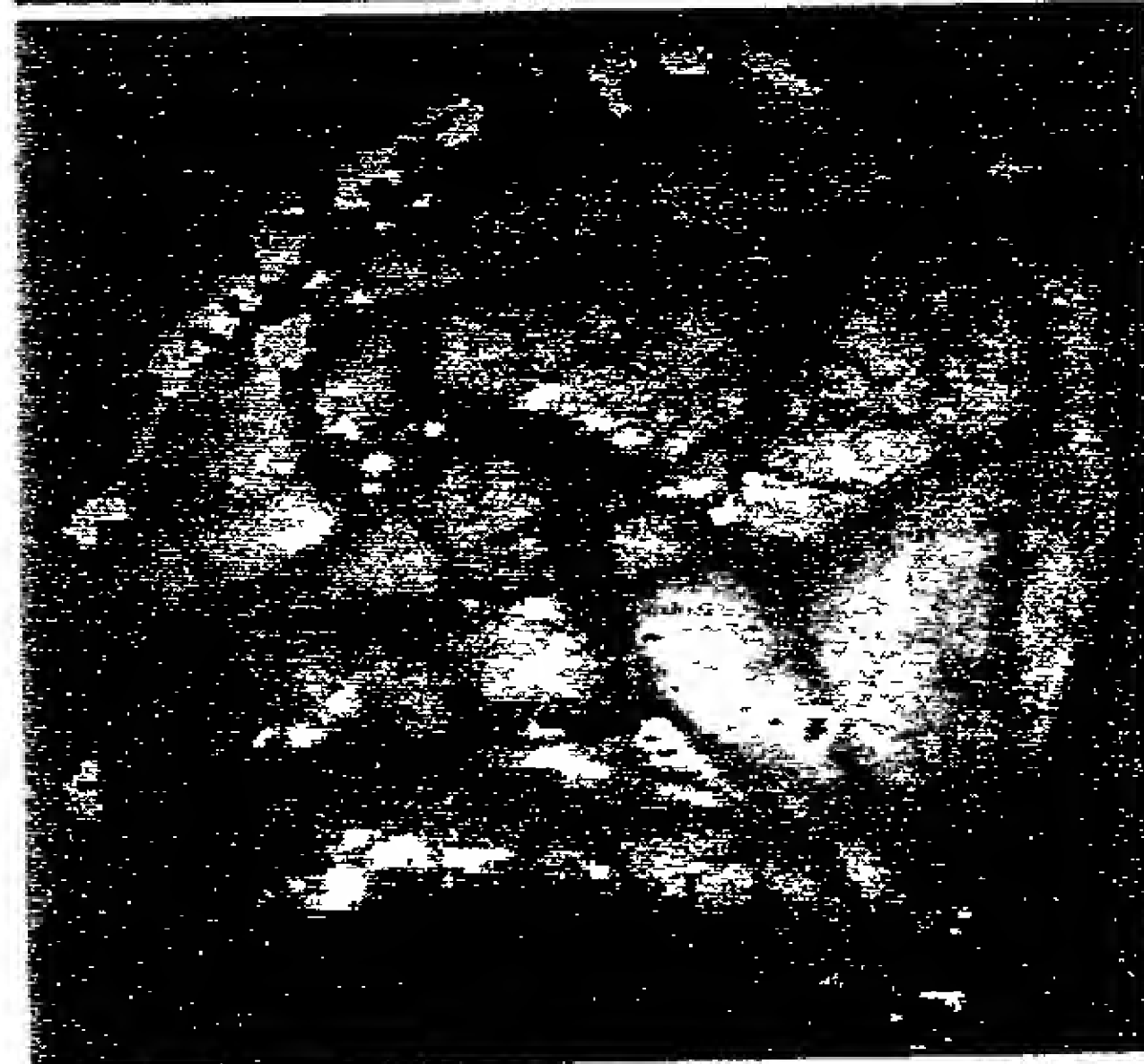

Fig. 25





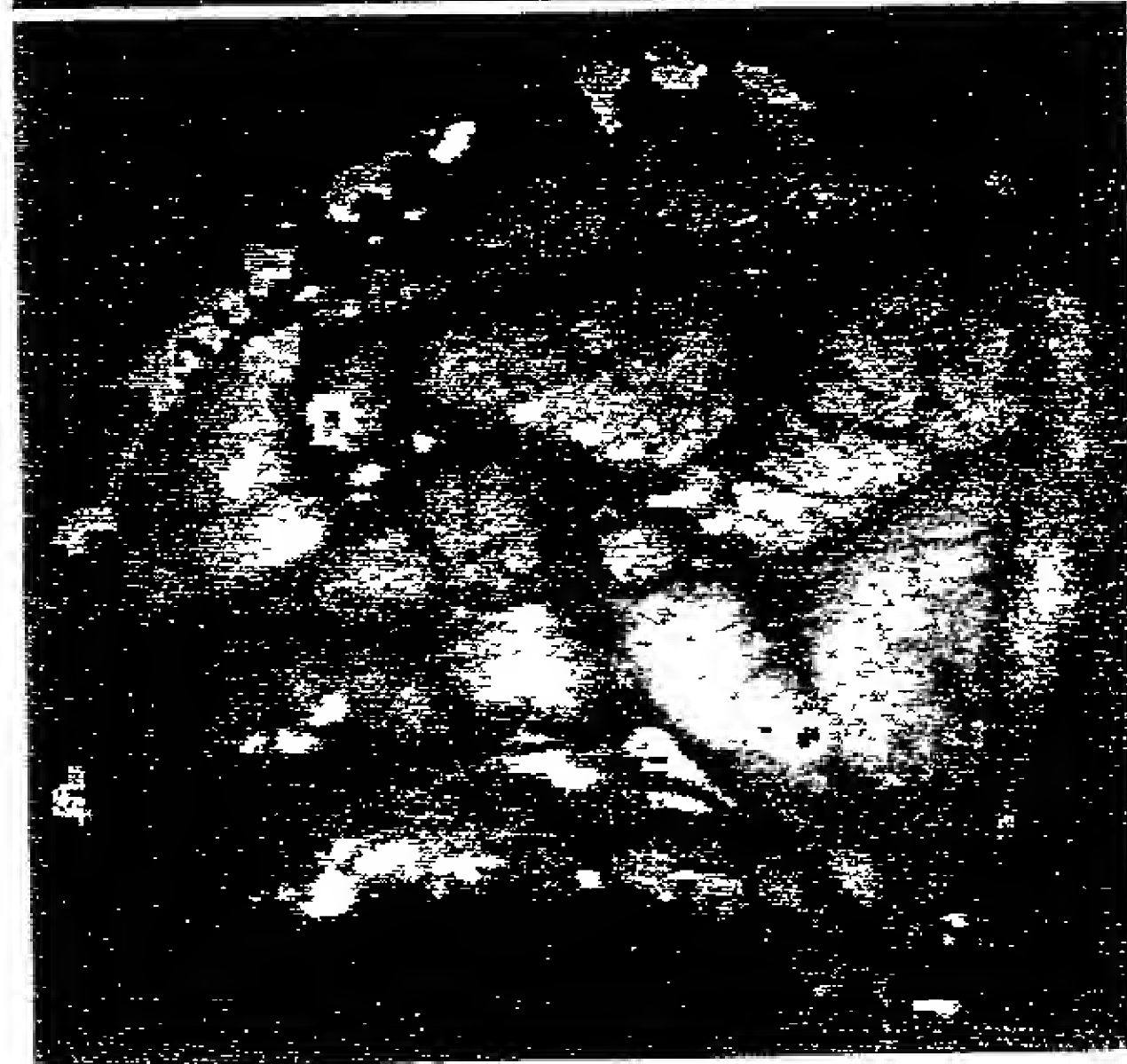

Fig. 26



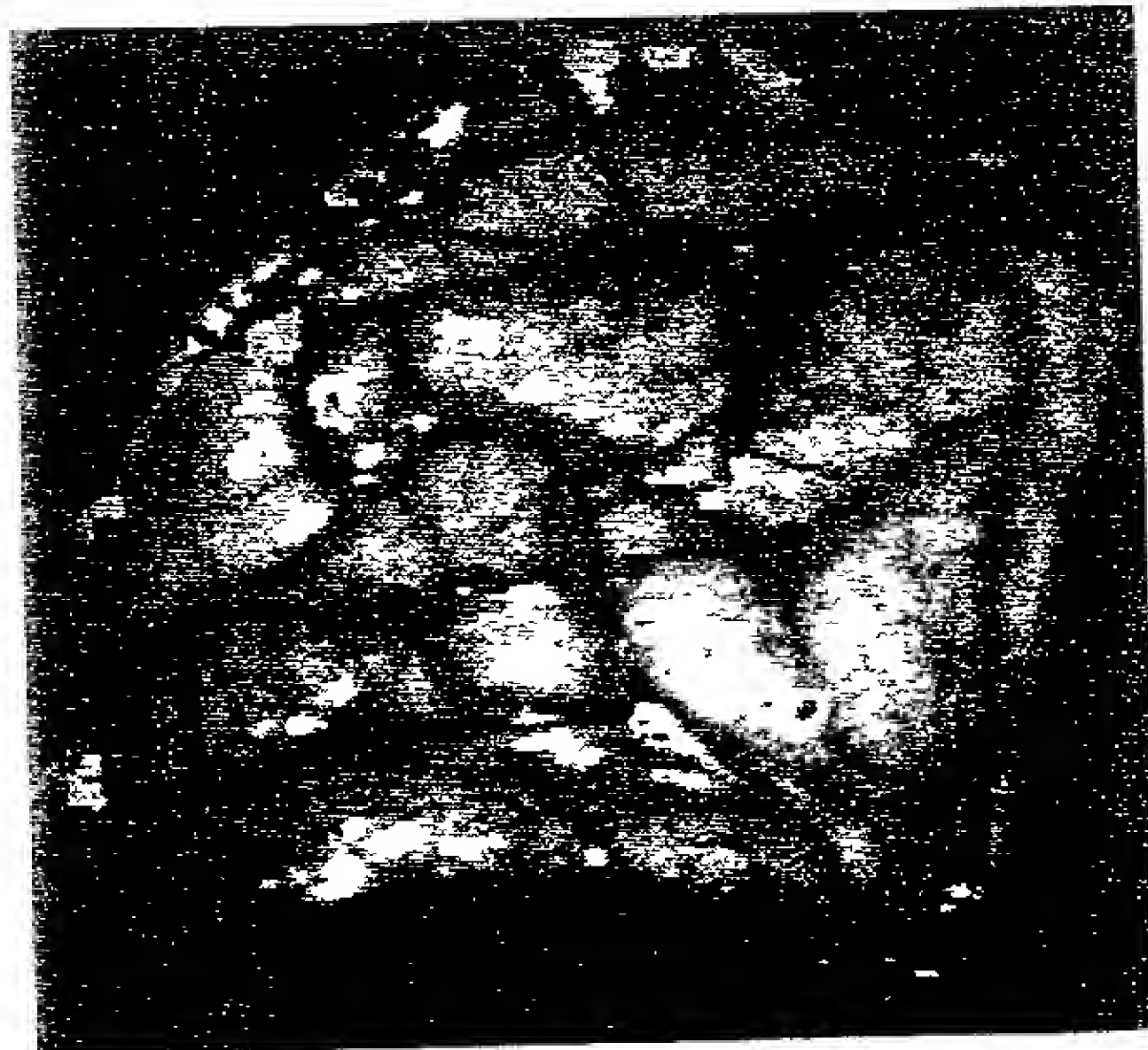

Fig. 27



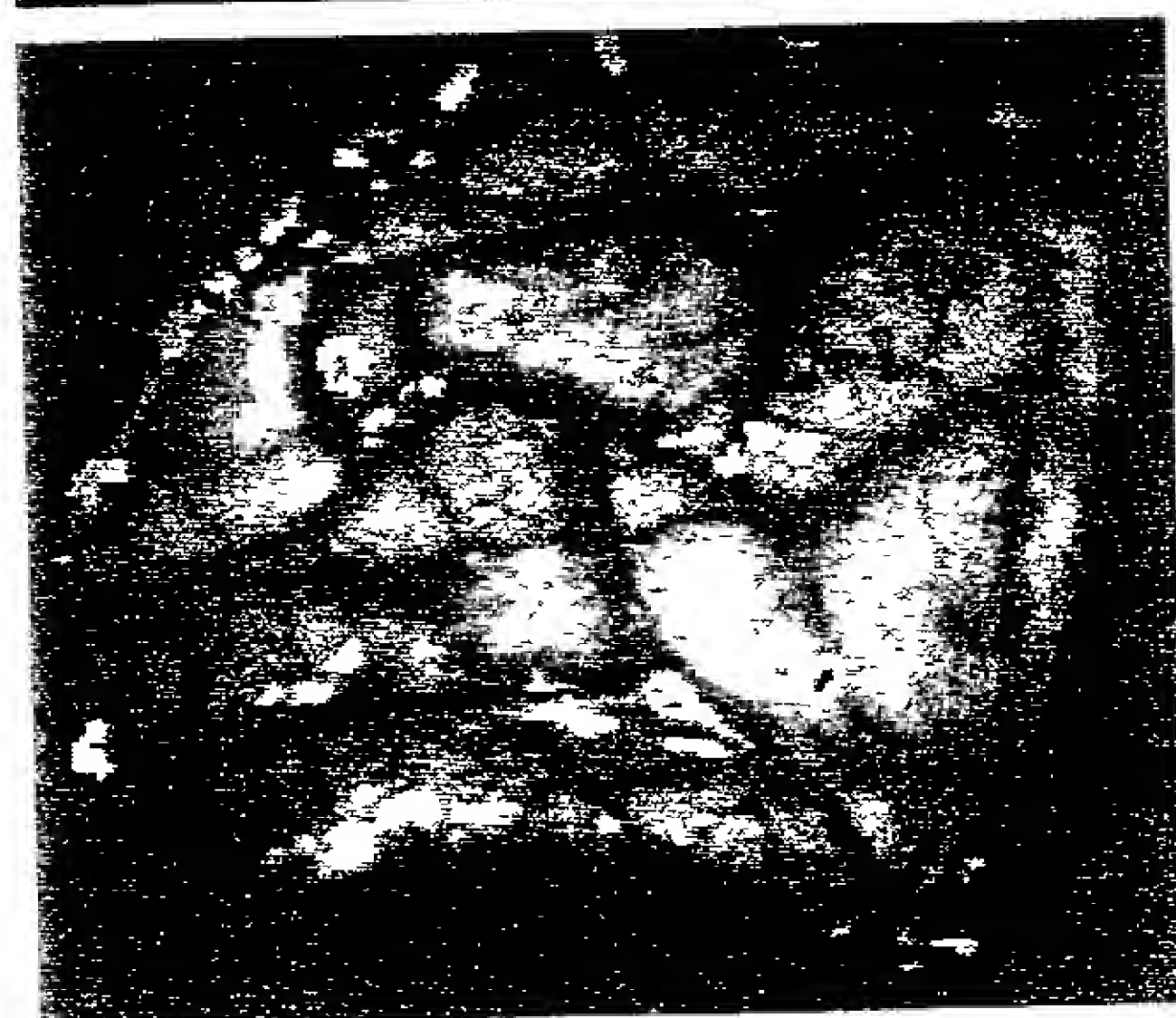

Fig. 28



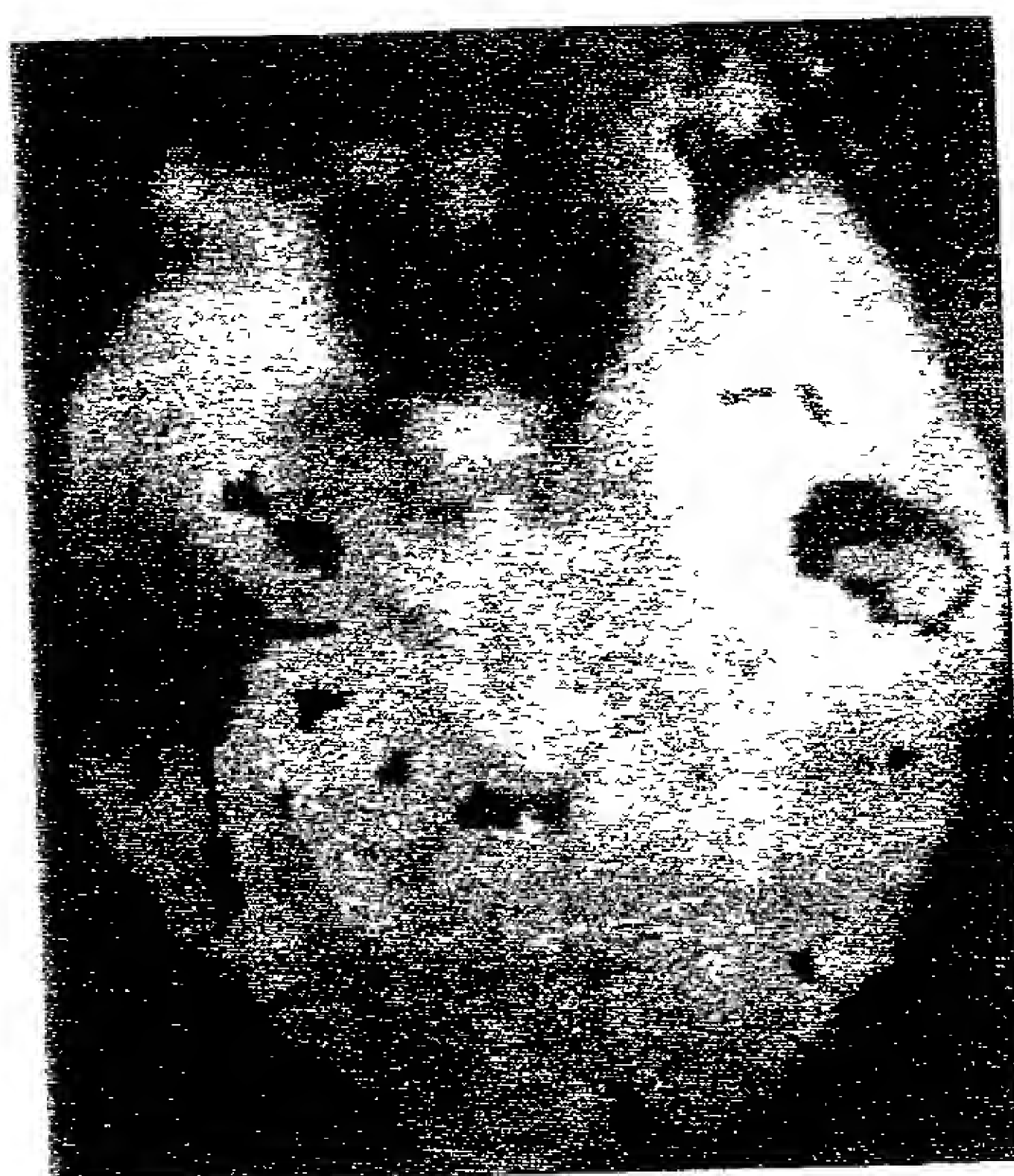

Fig. 29

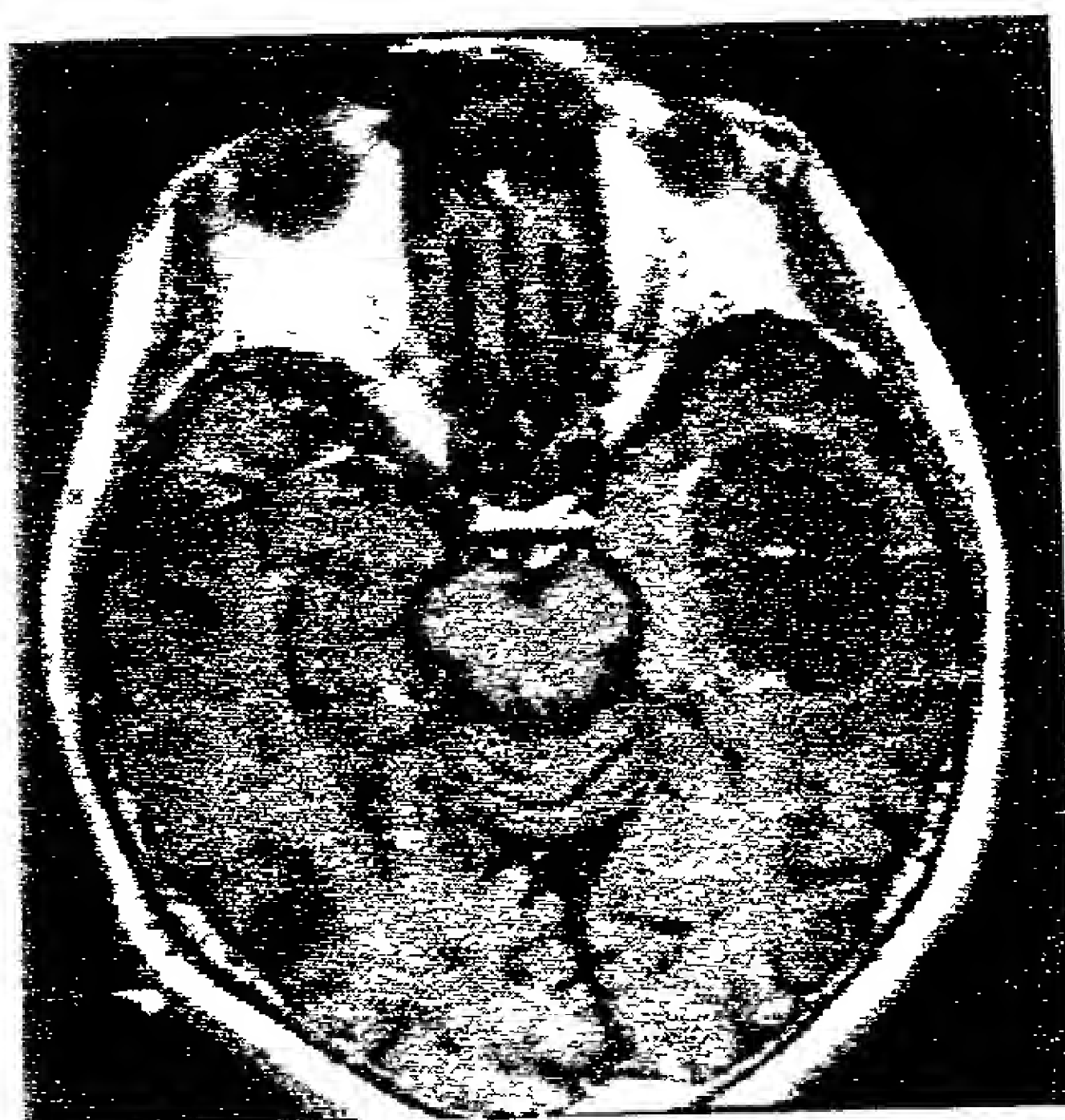

Fig. 30







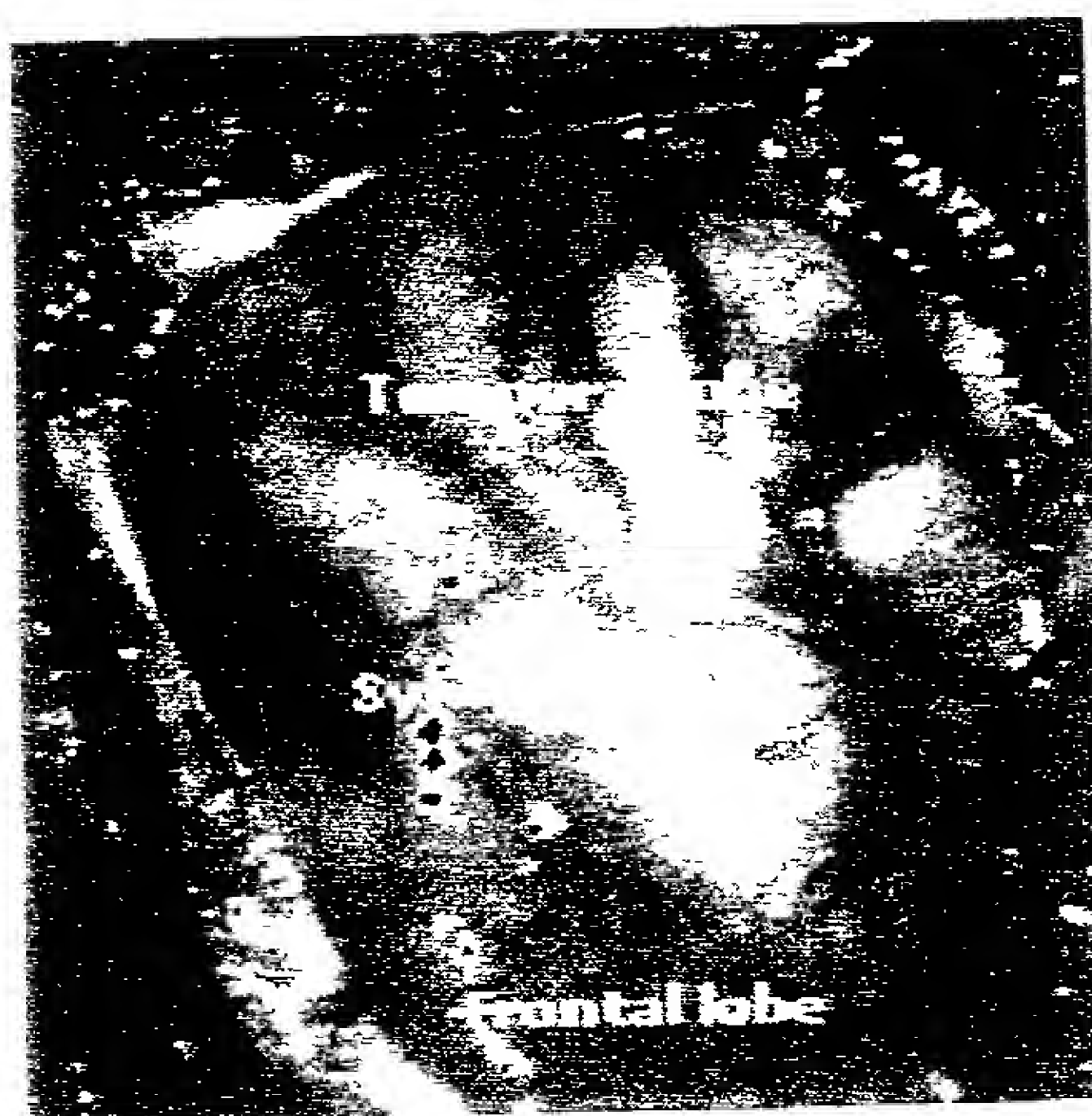

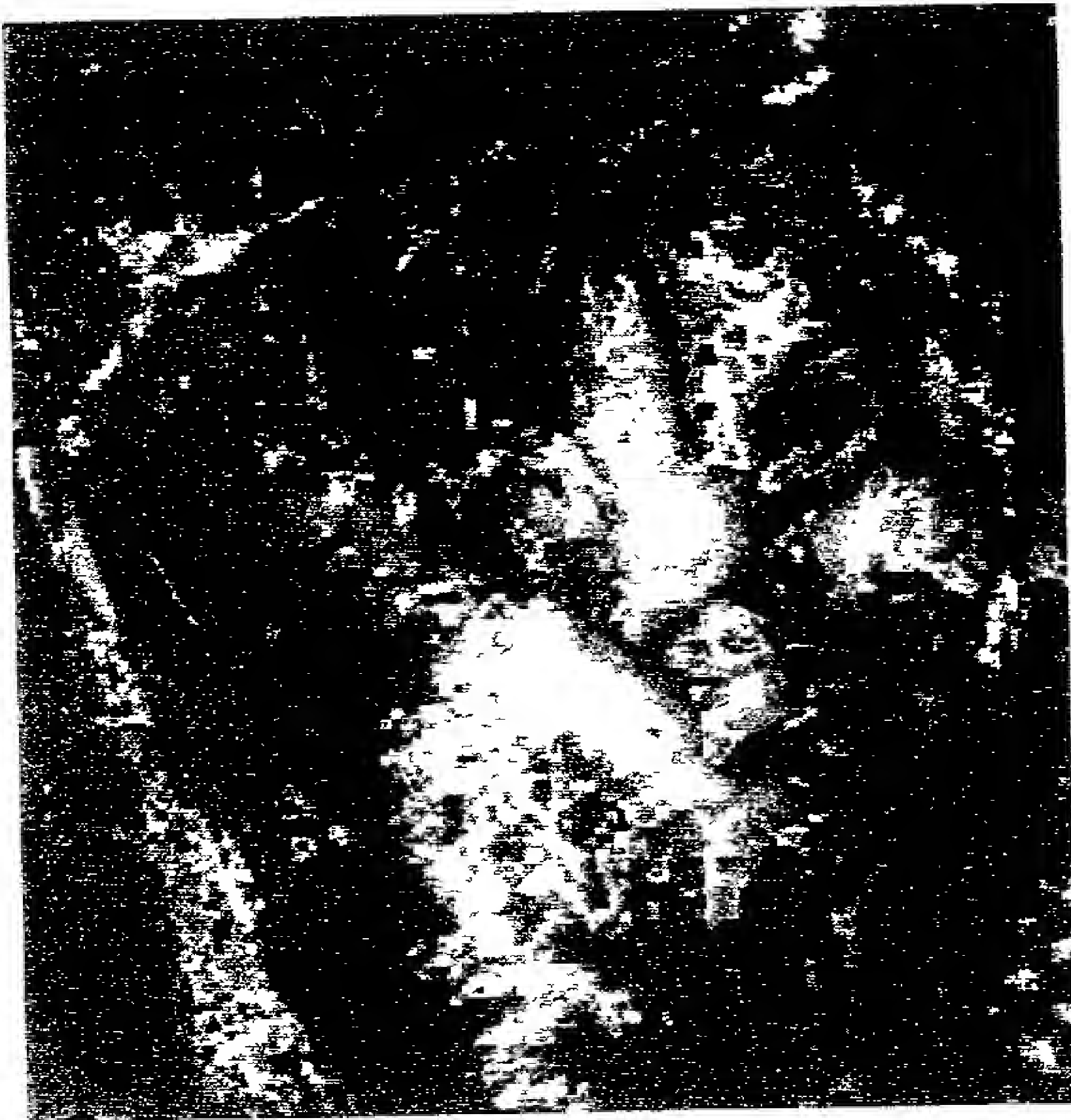

Fig. 31



Fig. 32

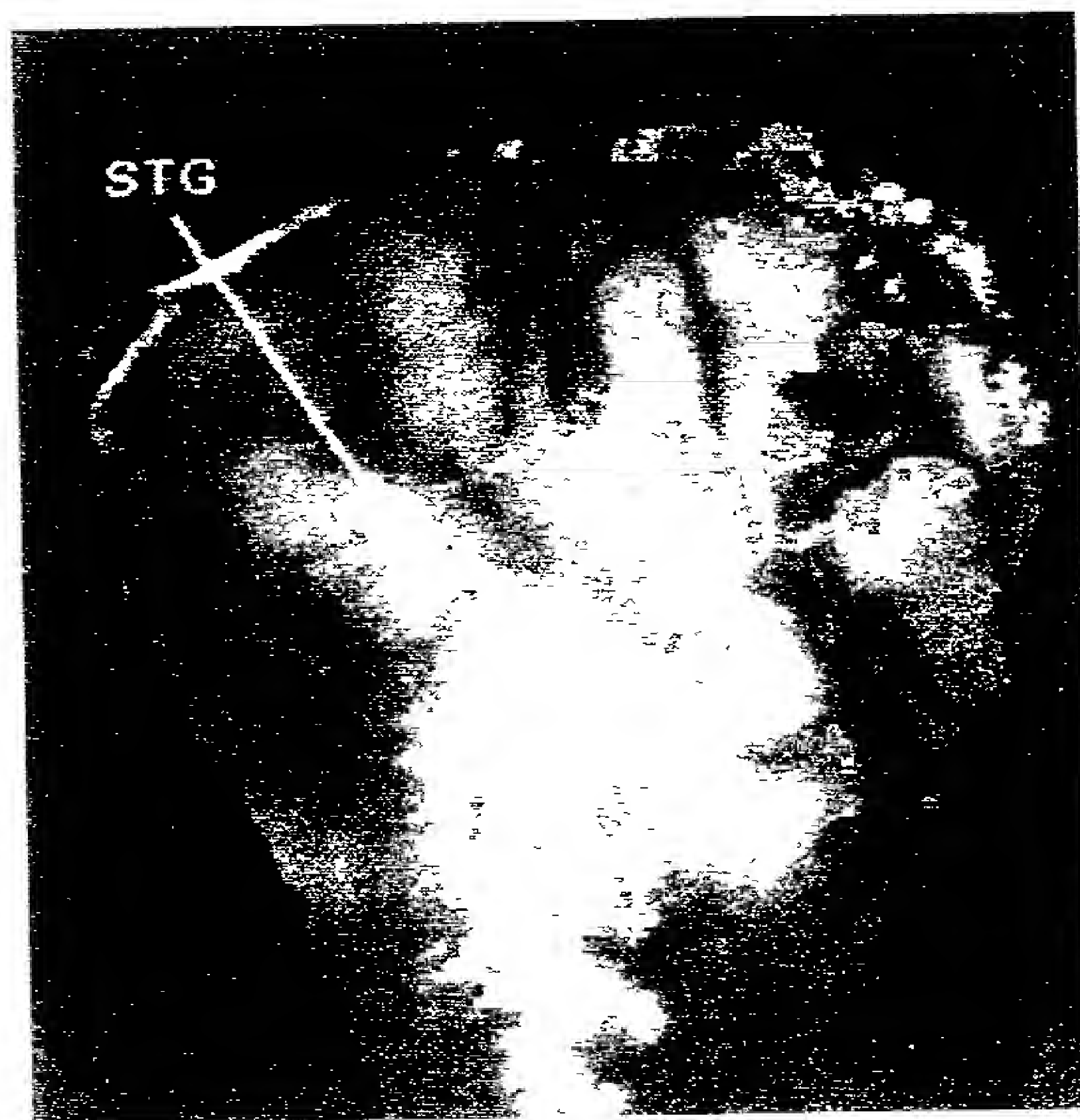

Fig. 33

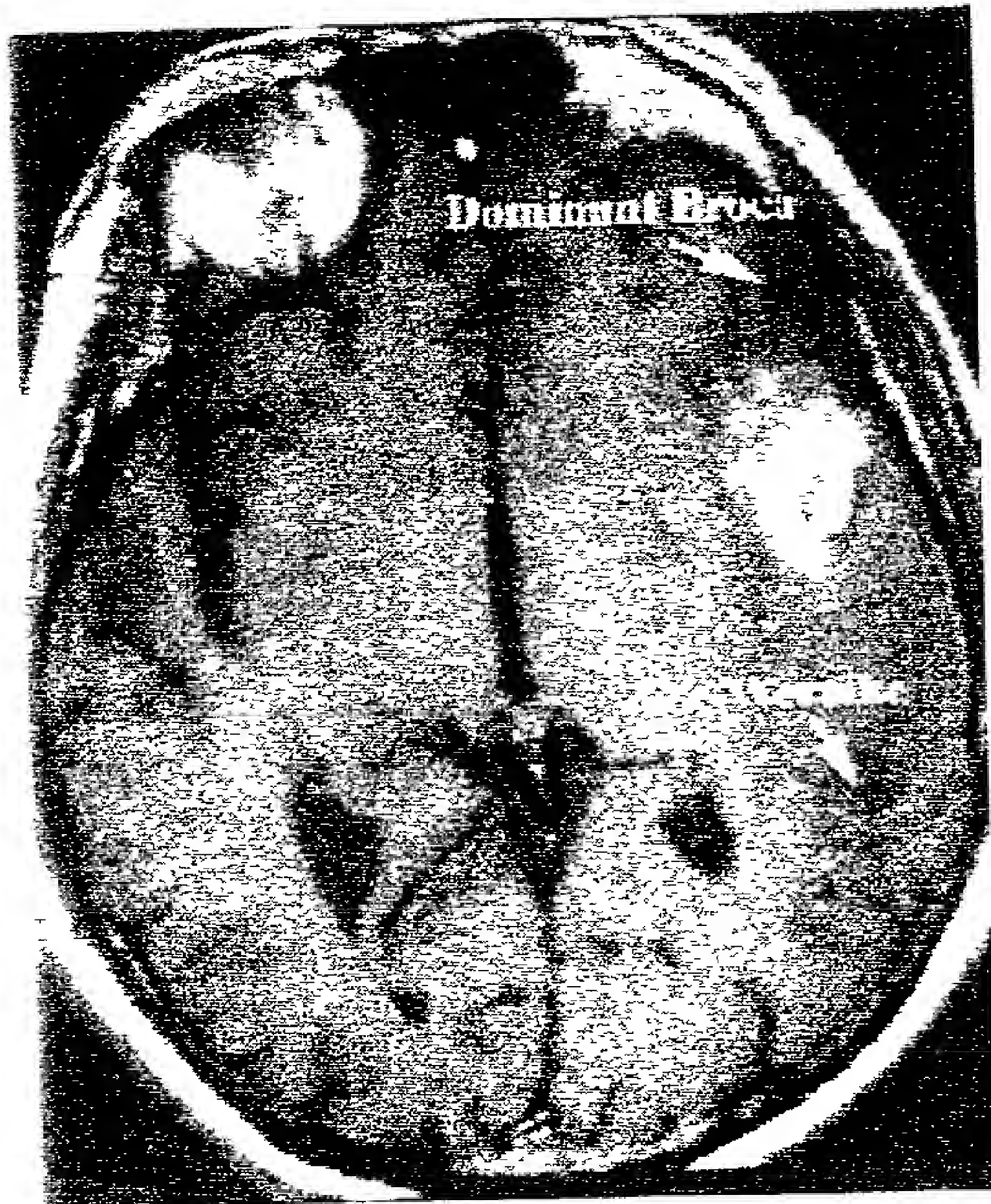

Fig. 34



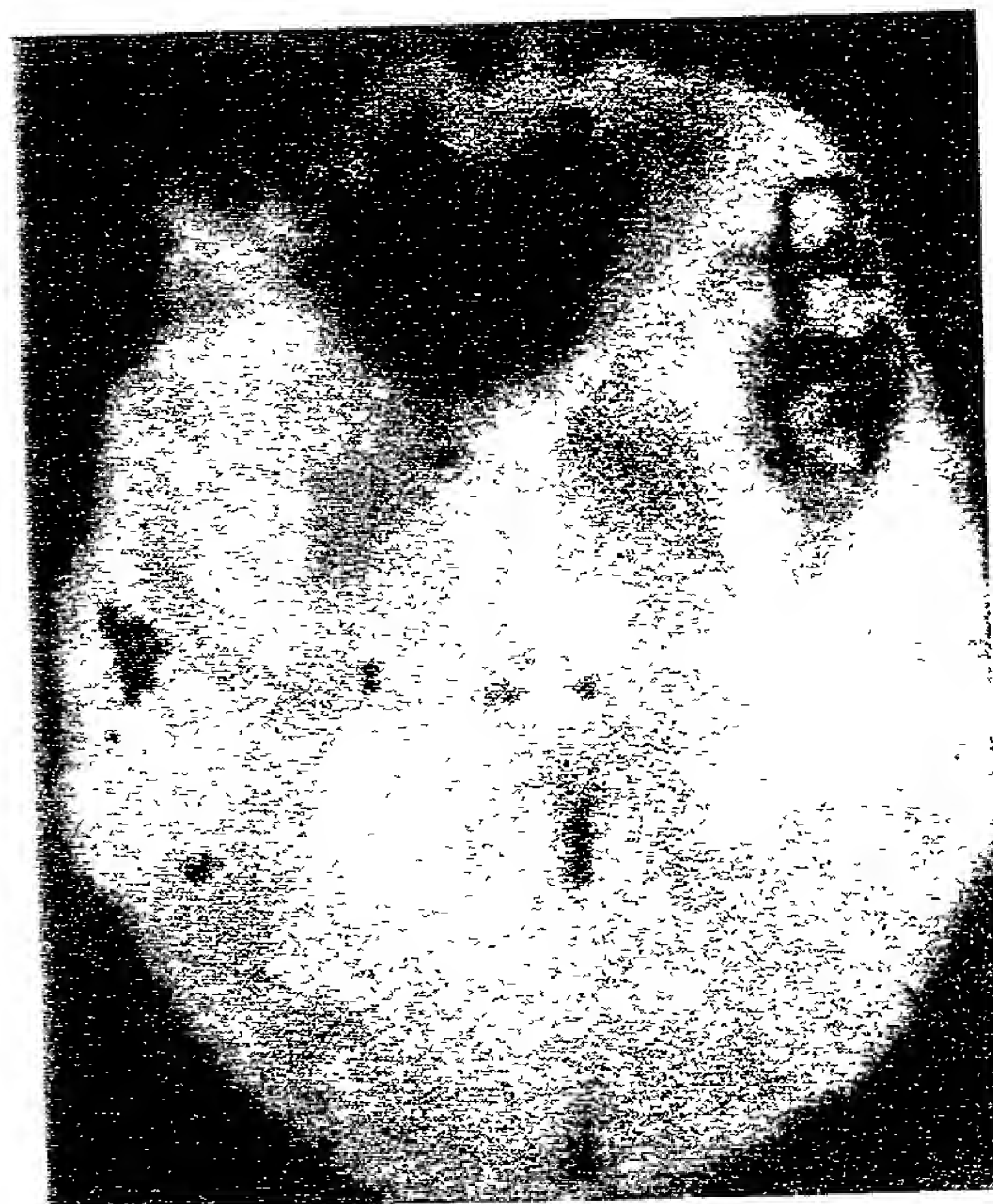

Fig. 35

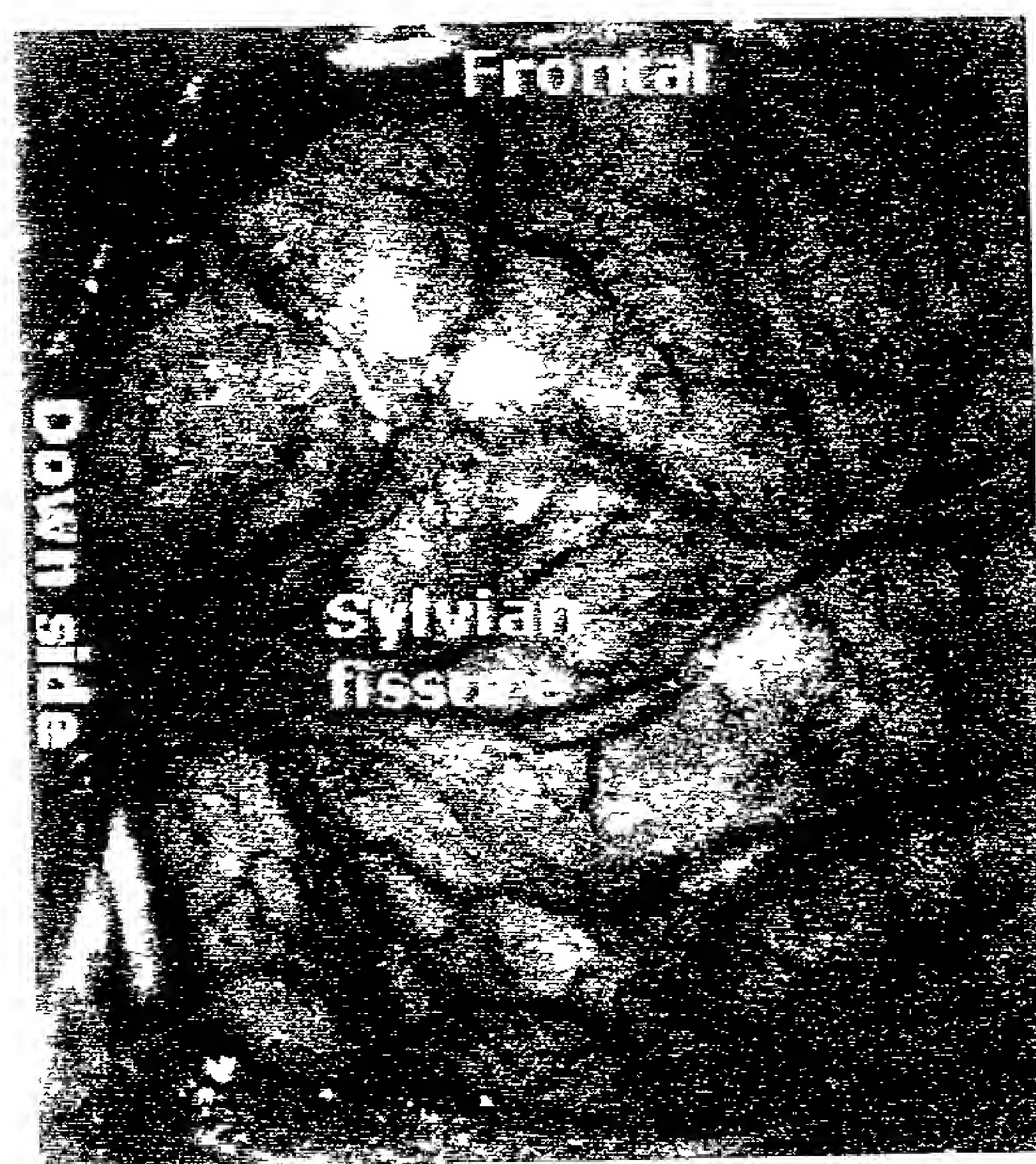

Fig. 36



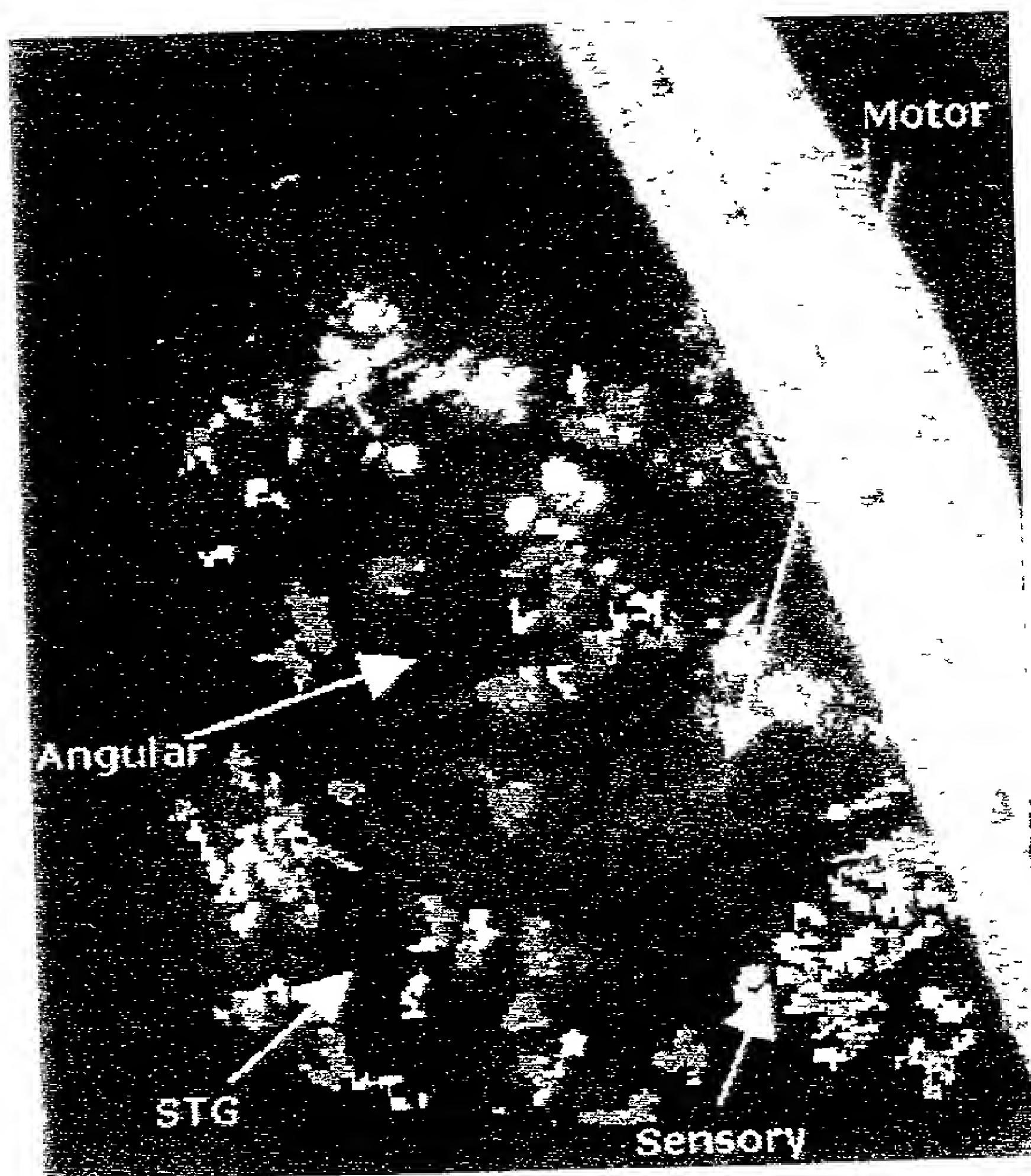

Fig. 37



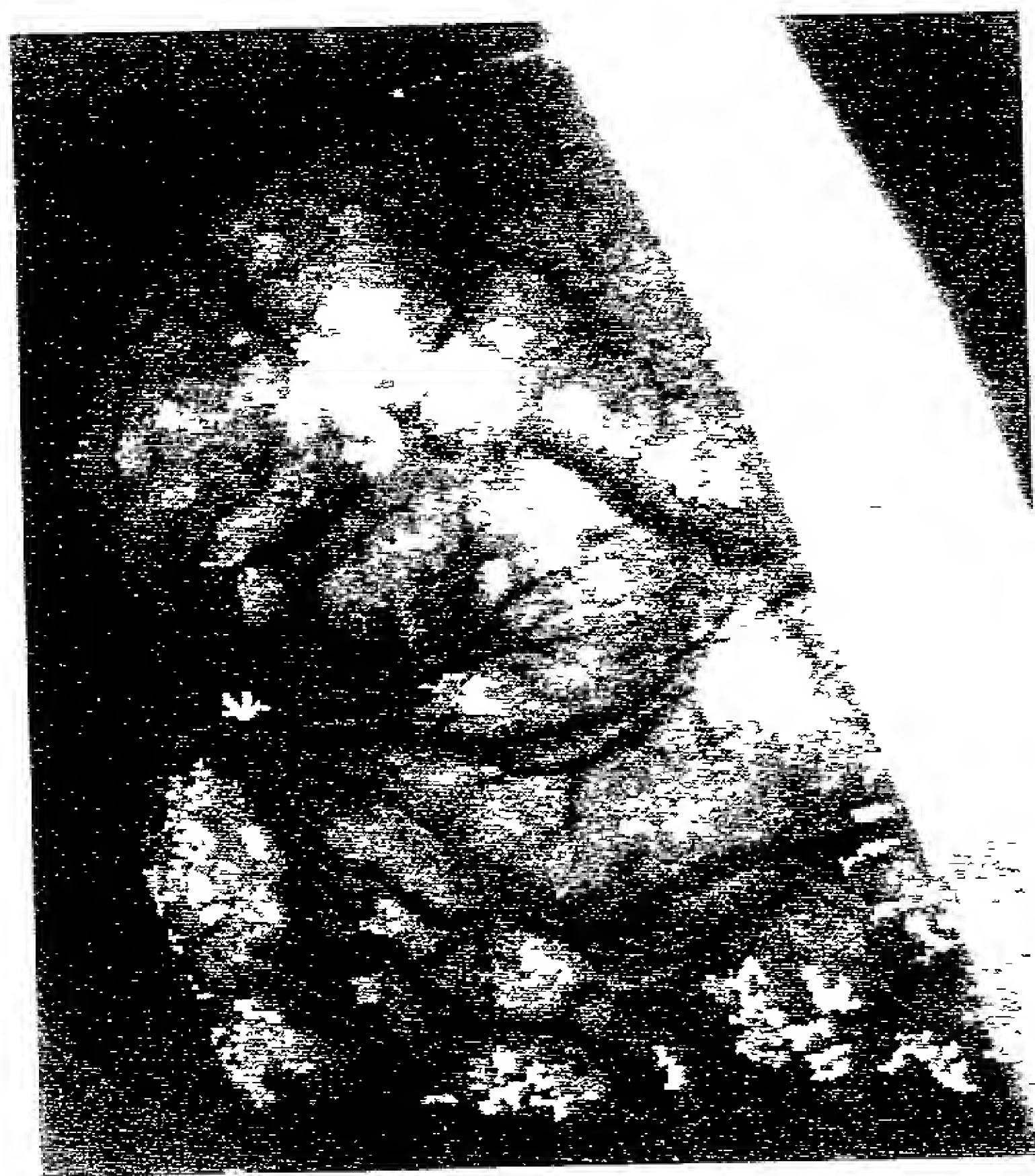

Fig. 38



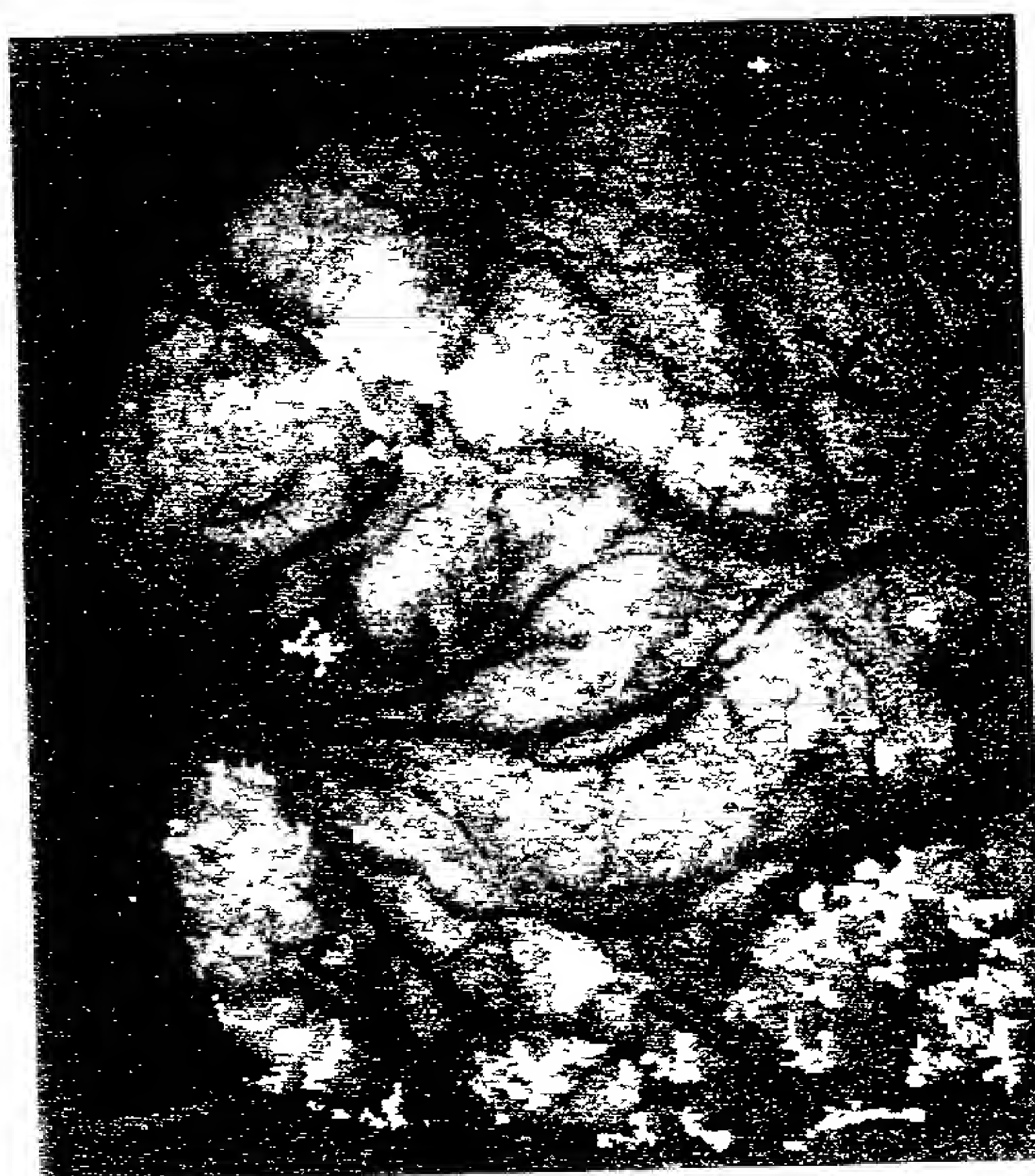

Fig. 39



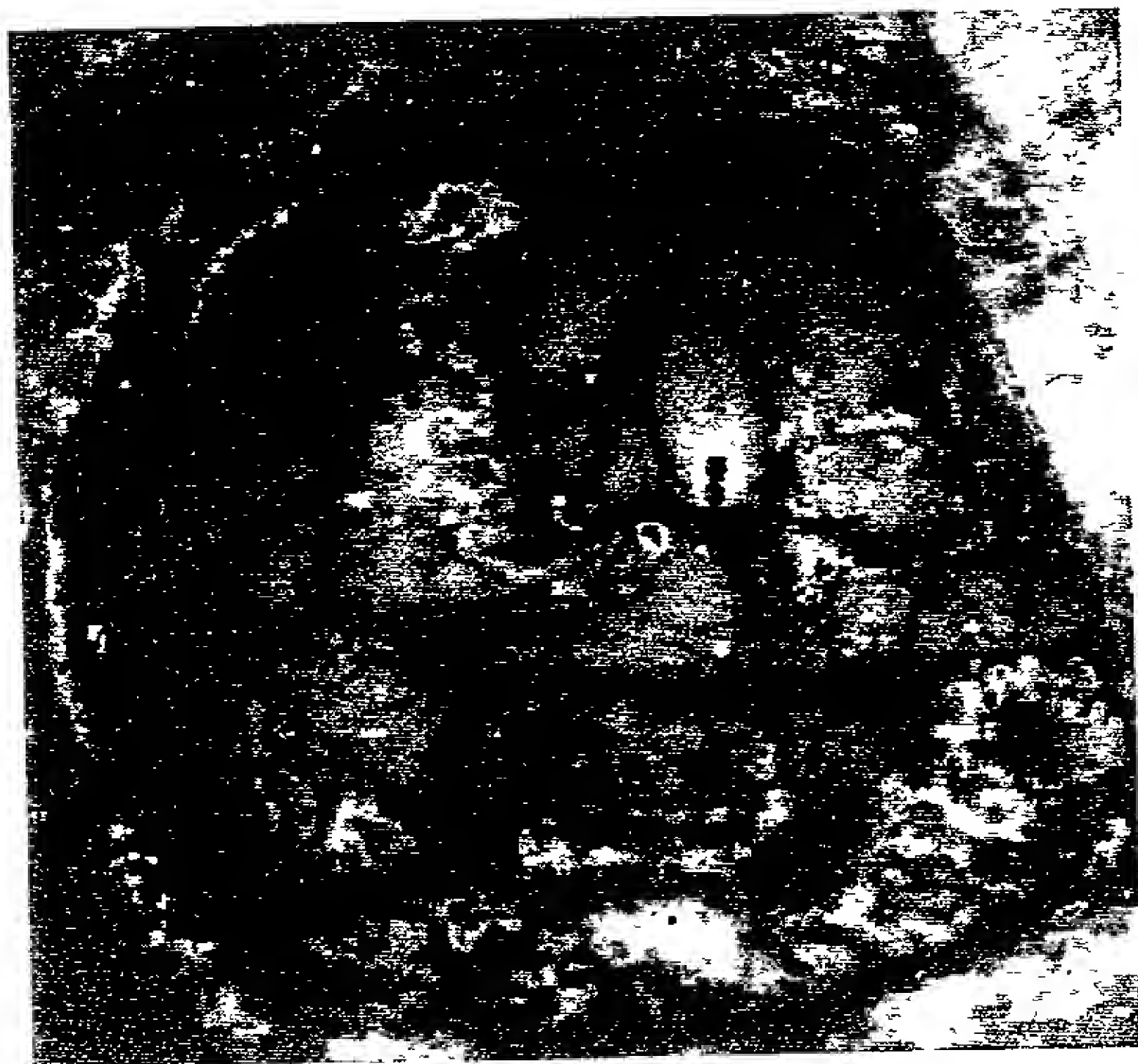

Fig. 40



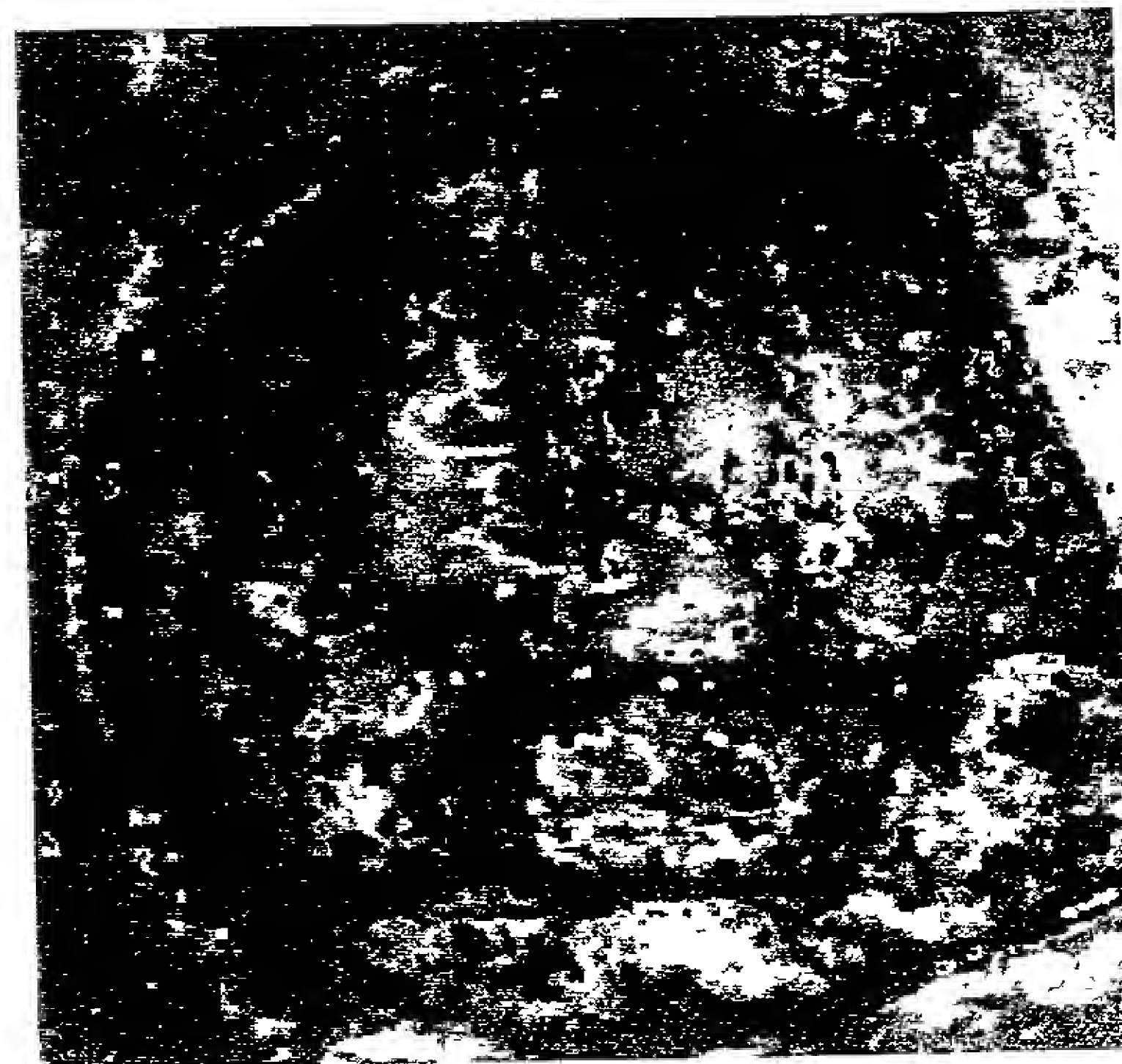

Fig. 41

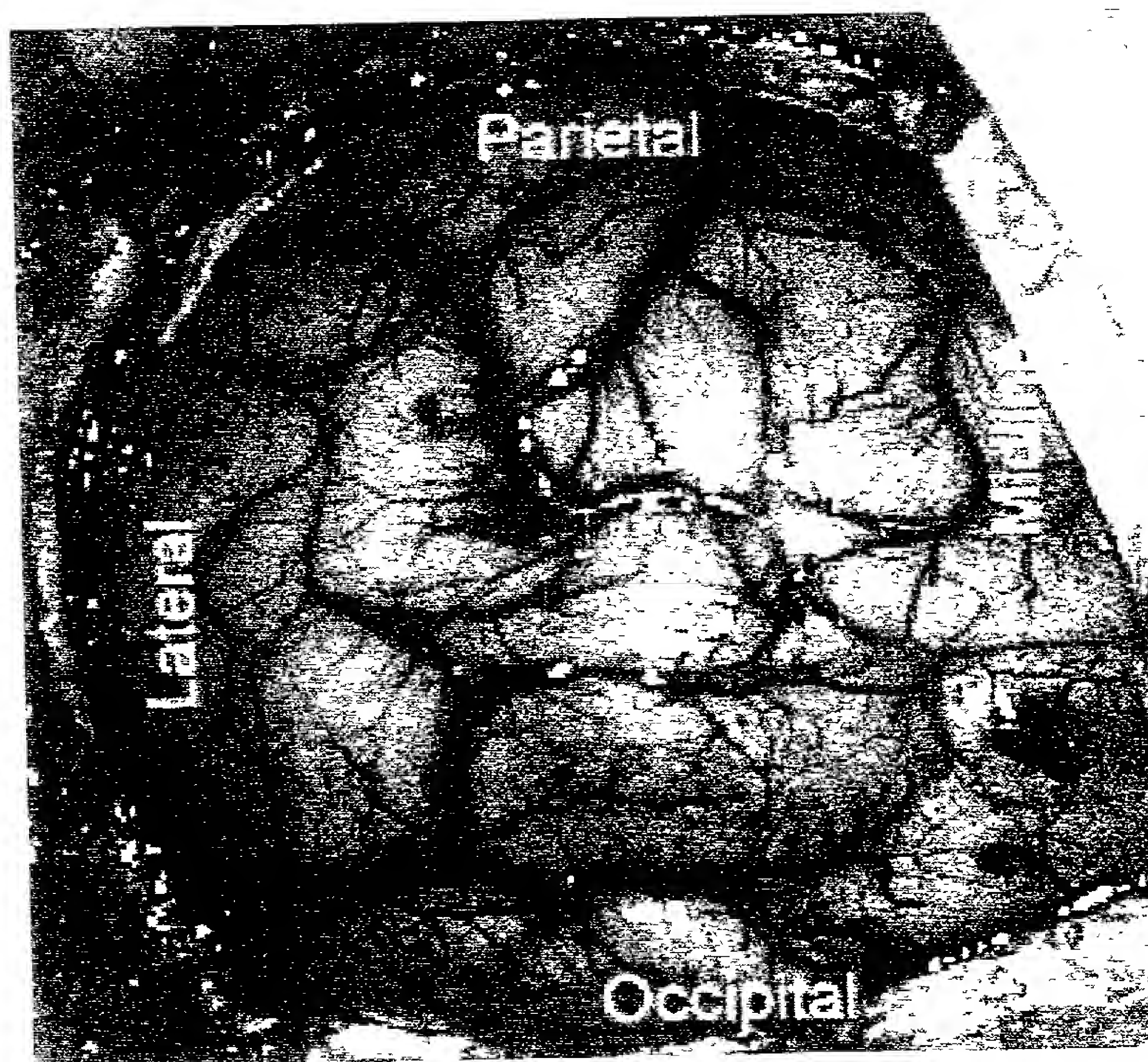

Fig. 42



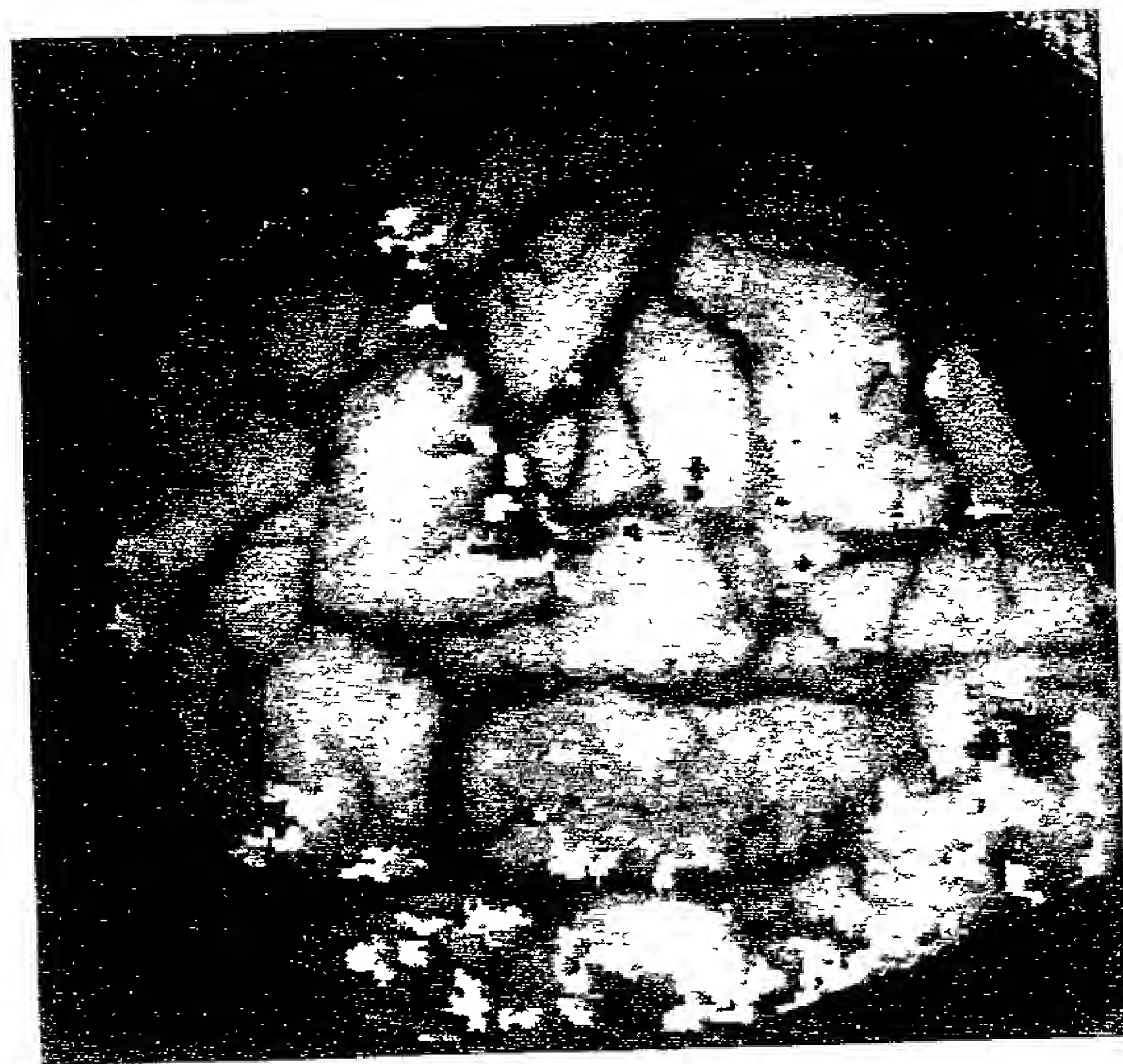

Fig. 43

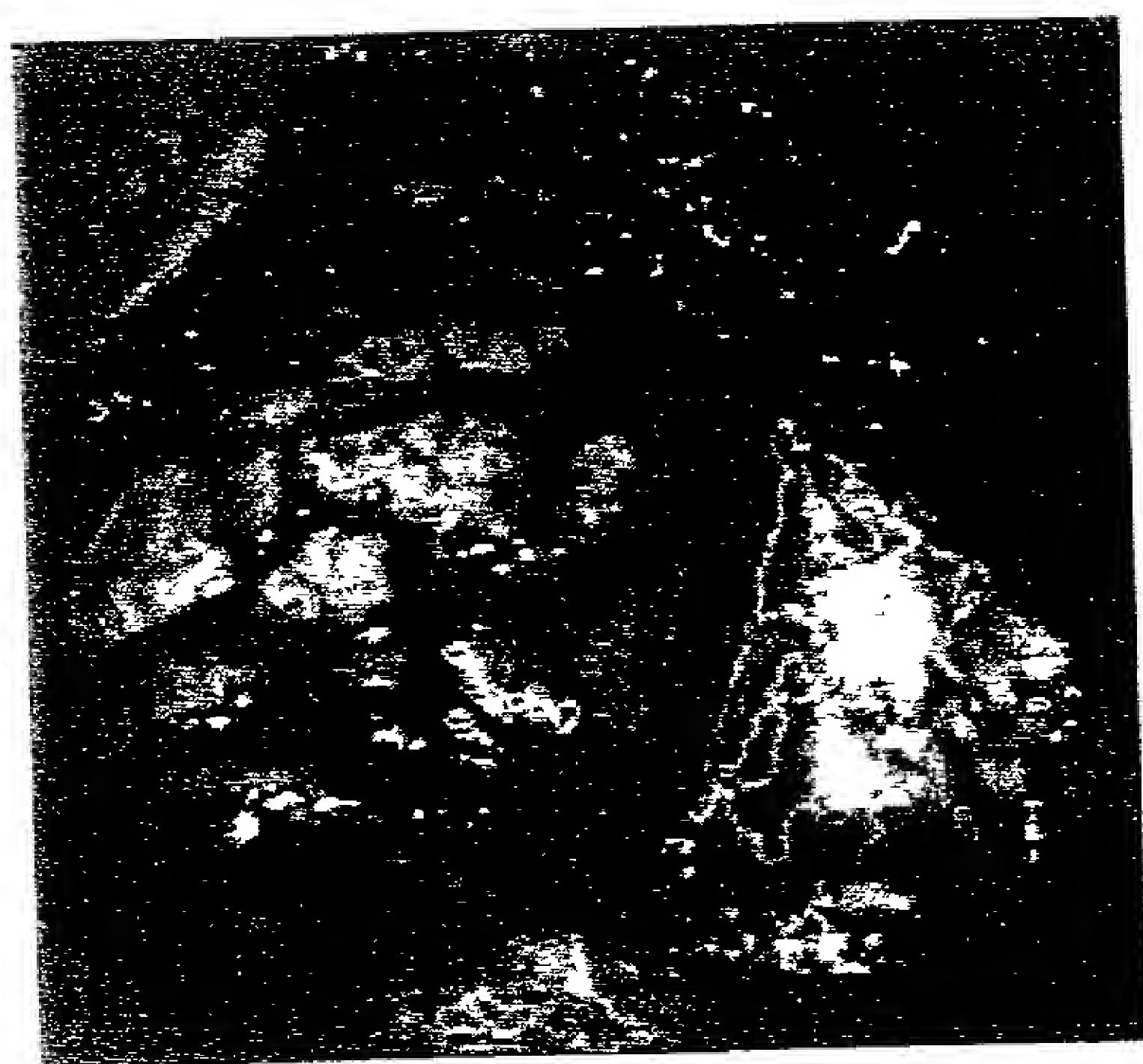

Fig. 44

Fig. 45

100% 90% 80% 70%

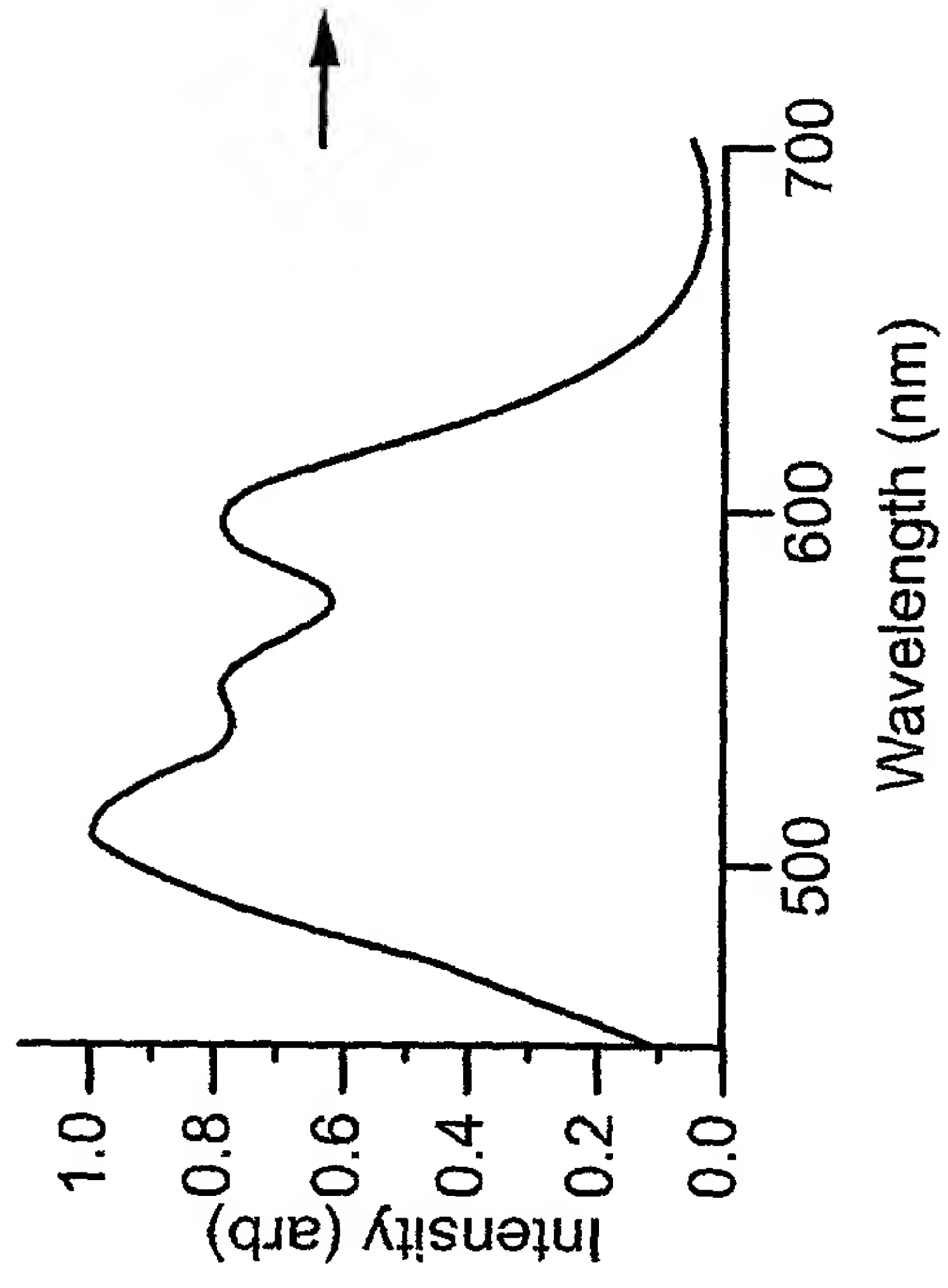

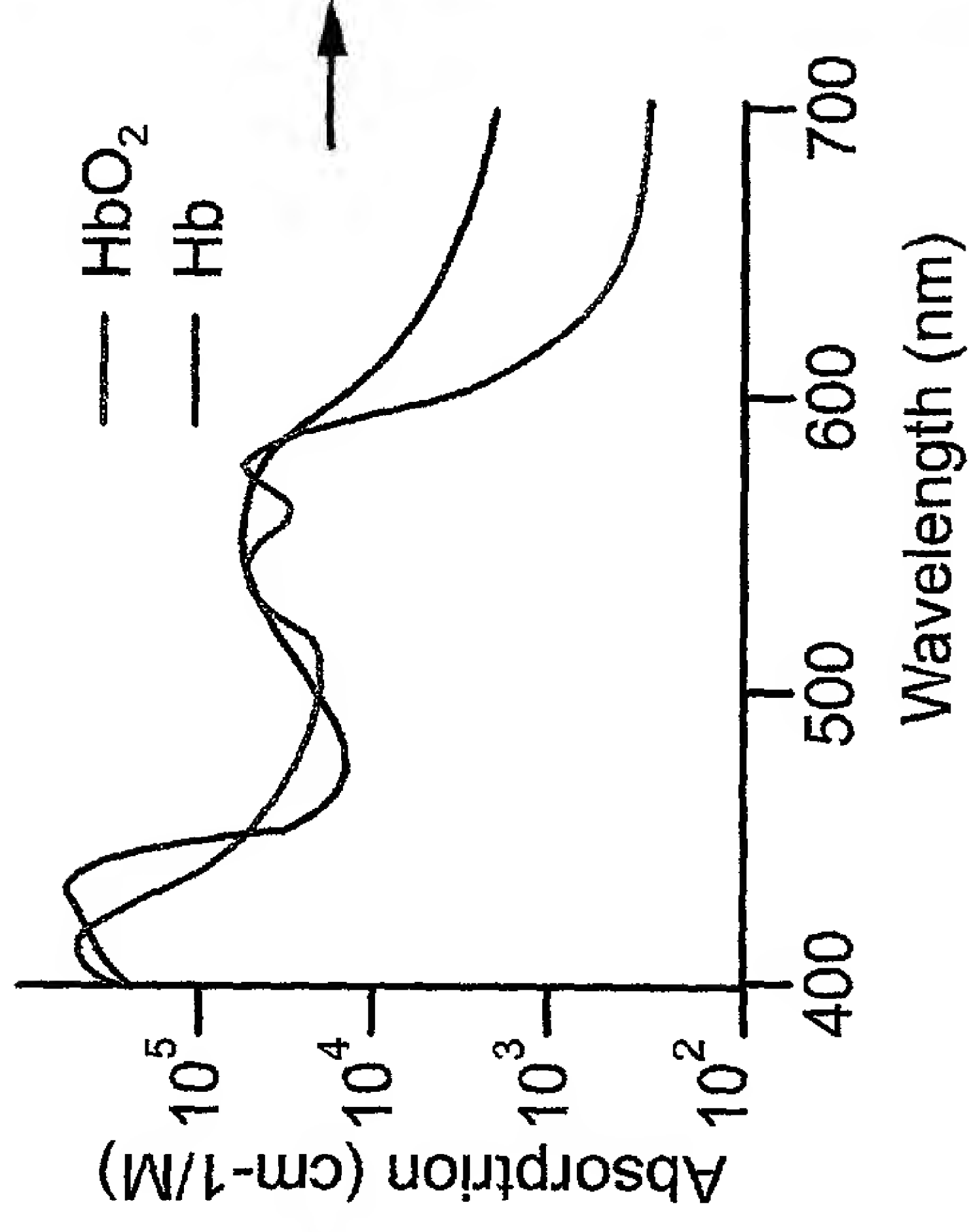

Fig. 46



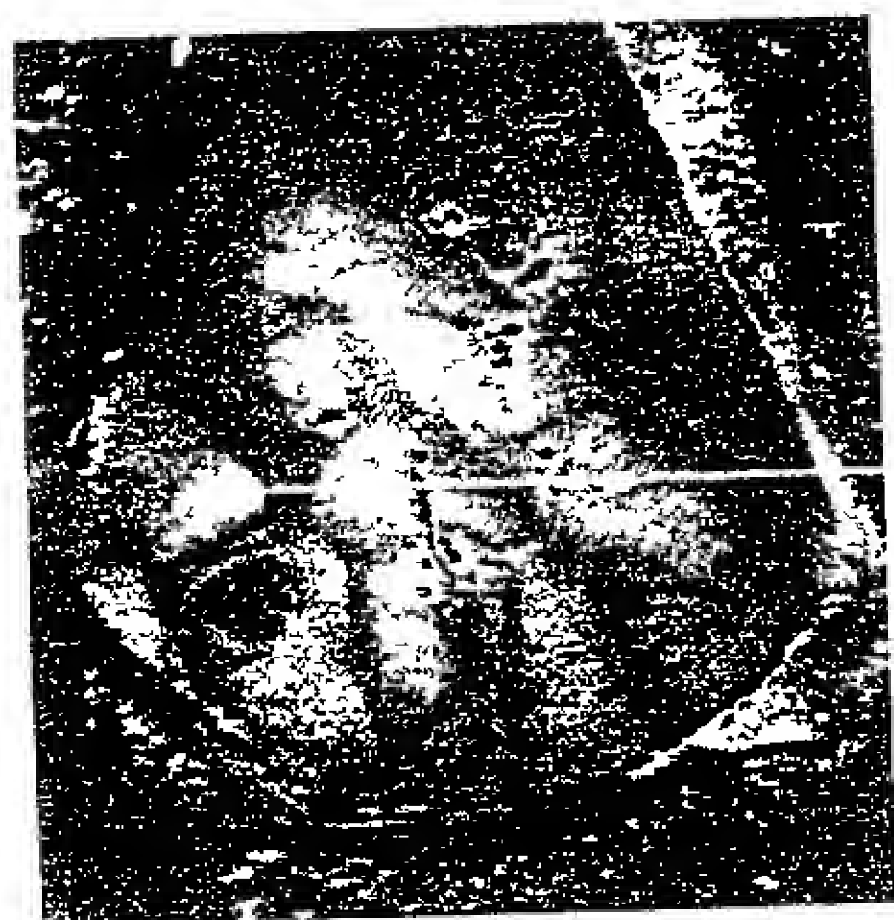

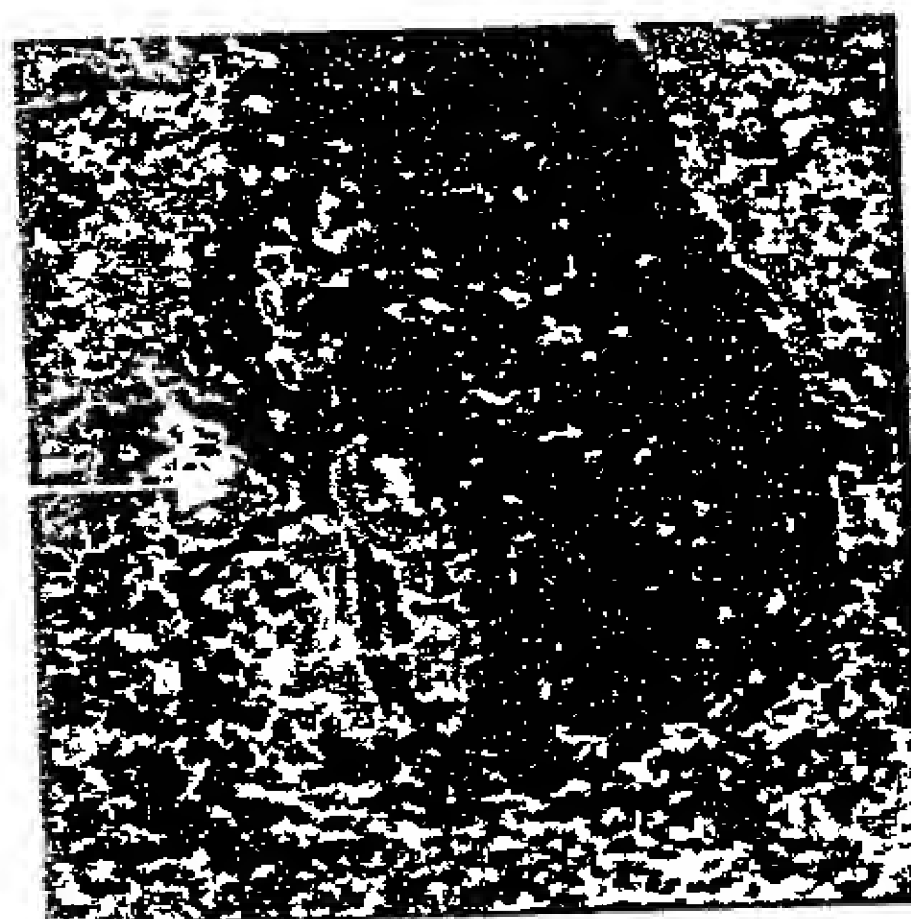

Fig. 47



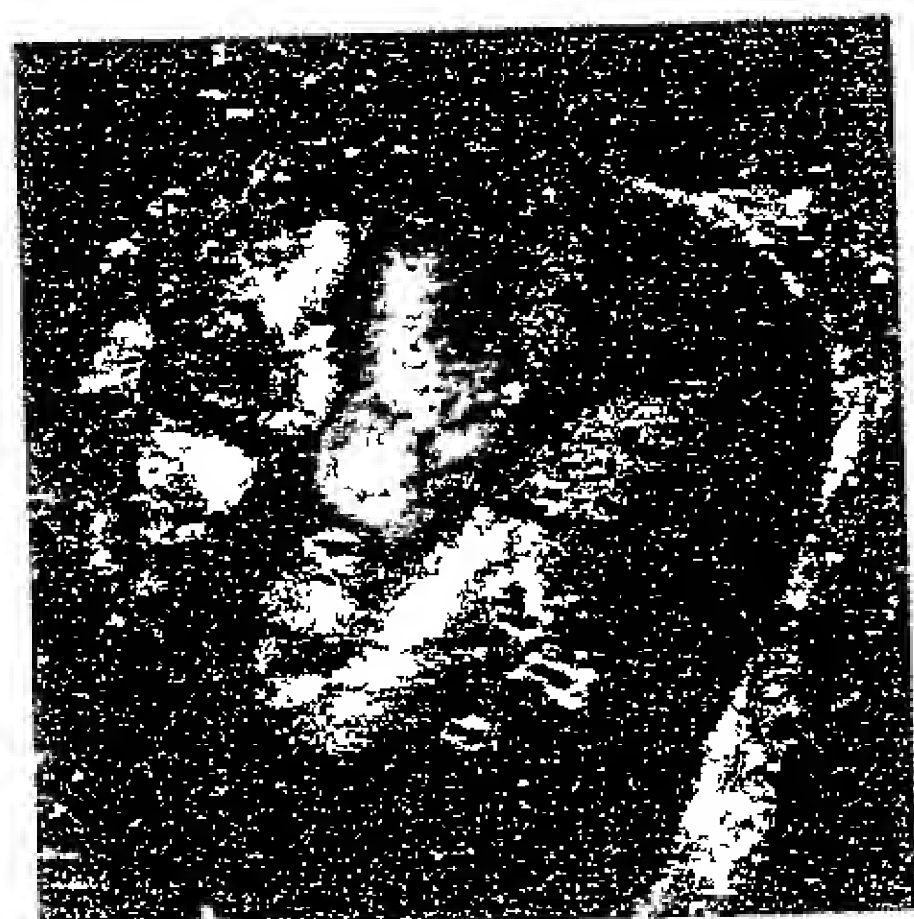

-



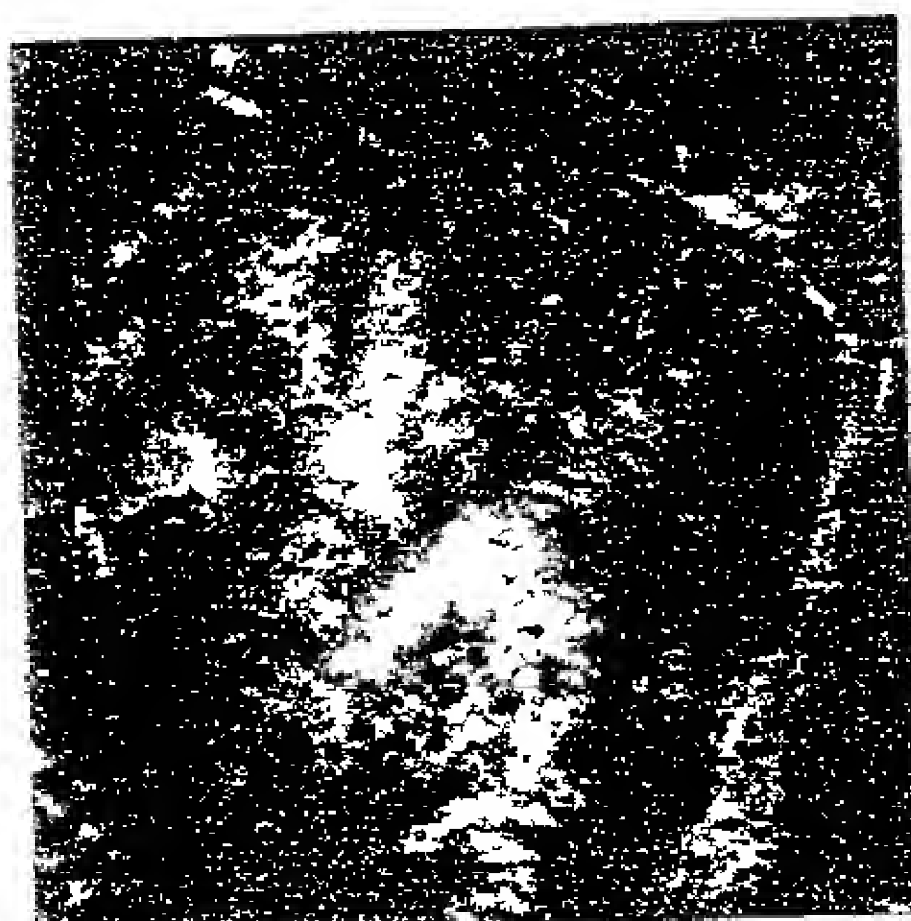

=



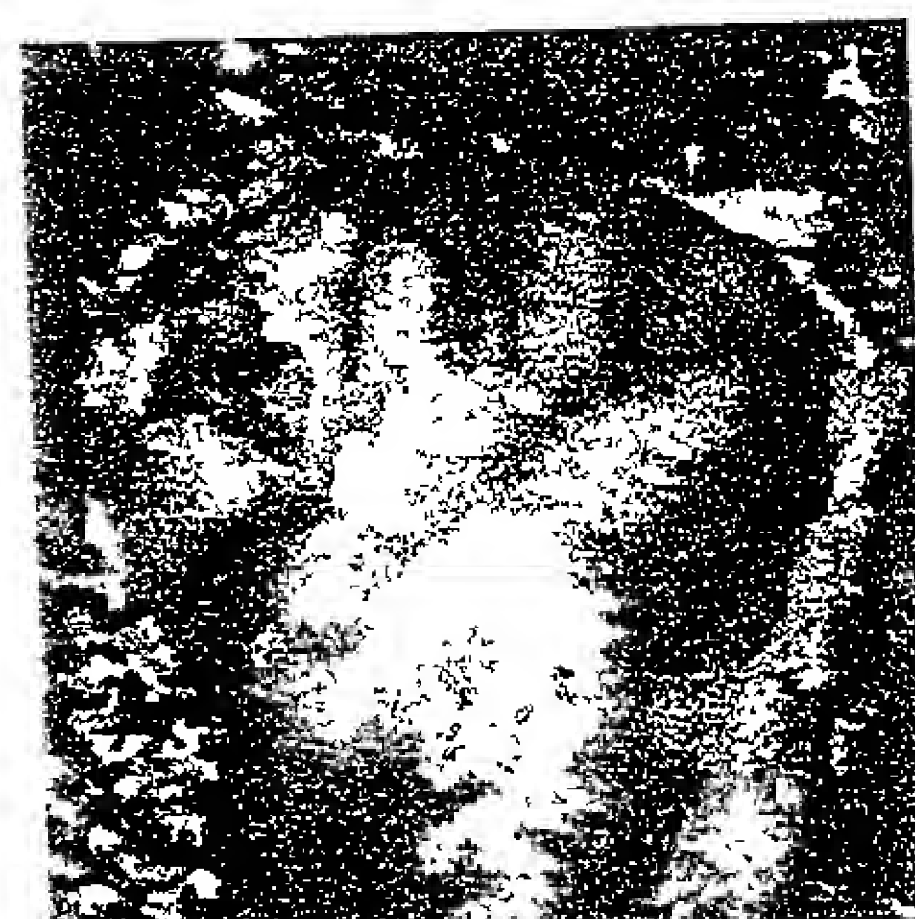

Fig. 48



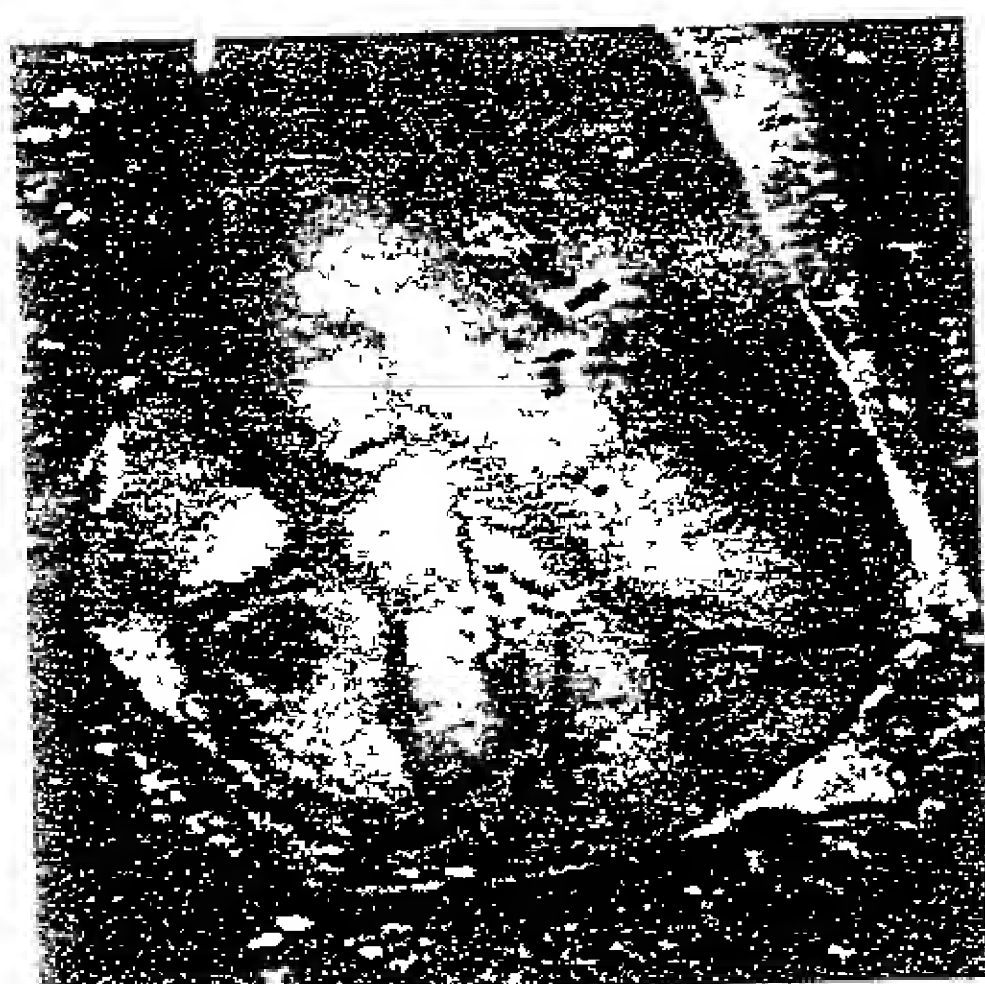

+



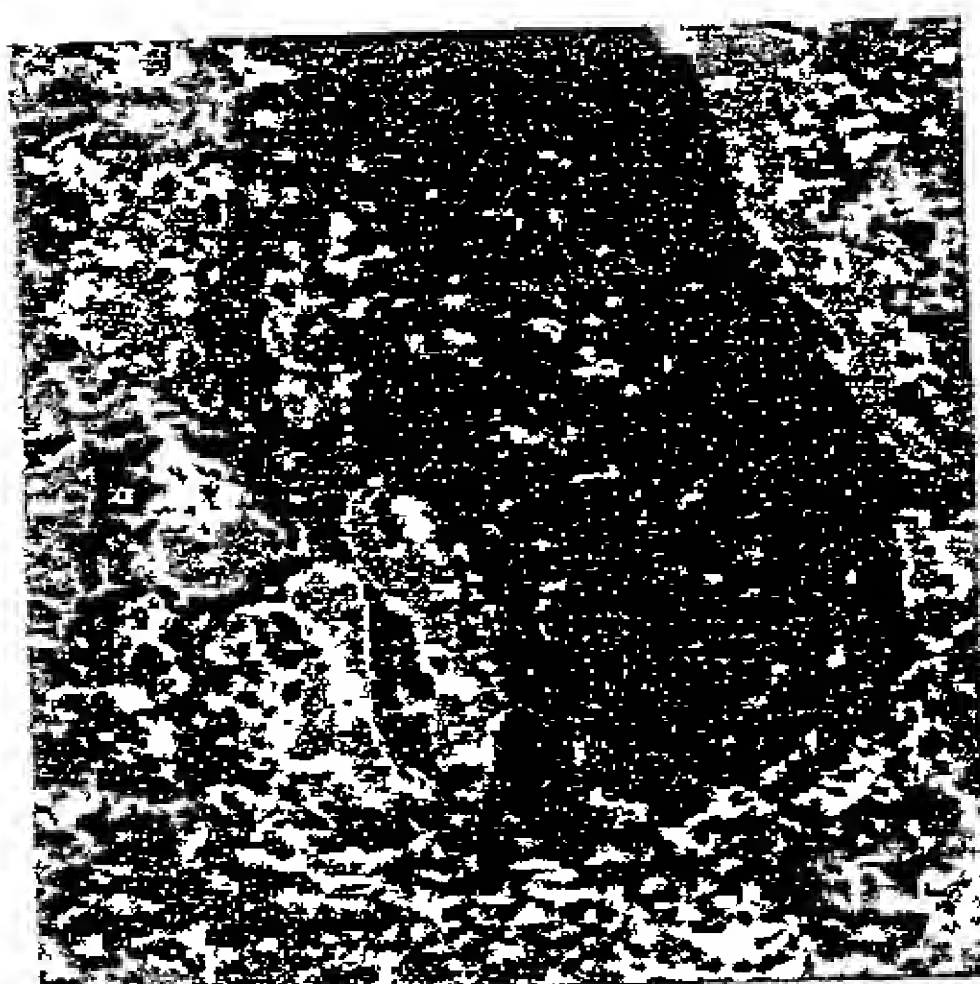

=



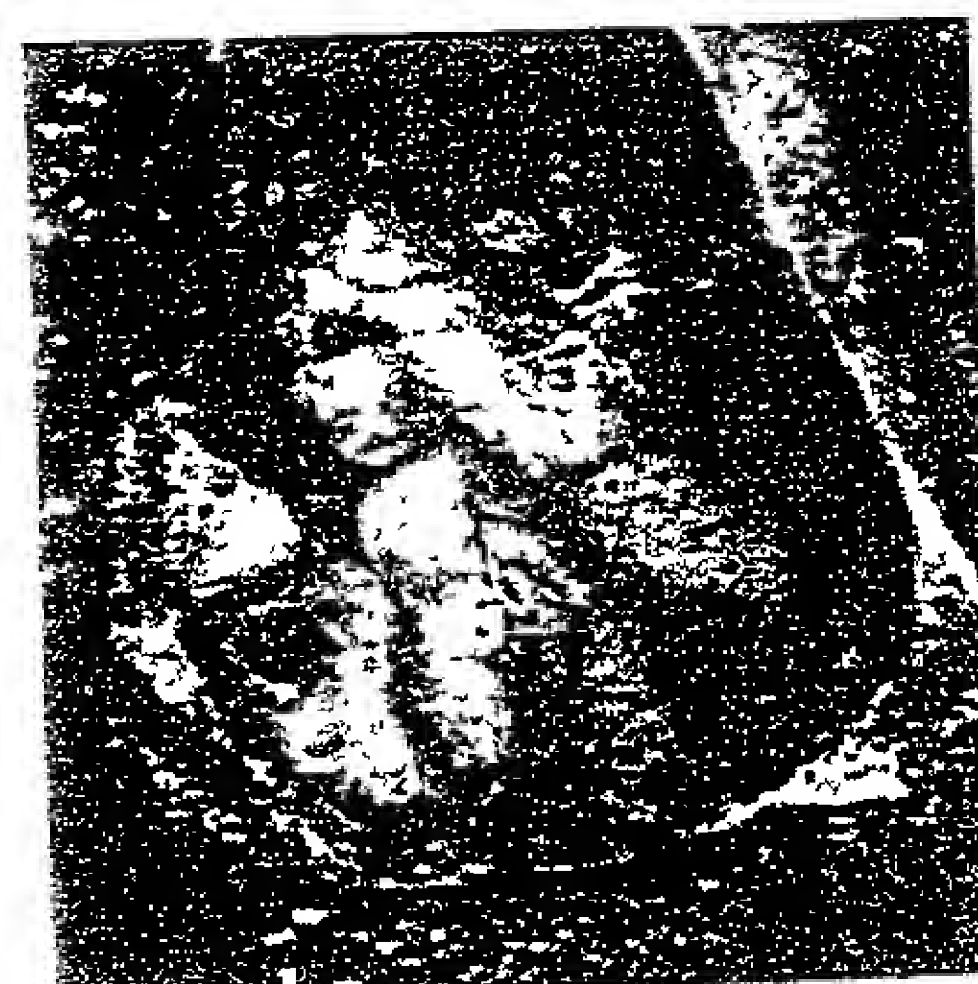

Fig. 49



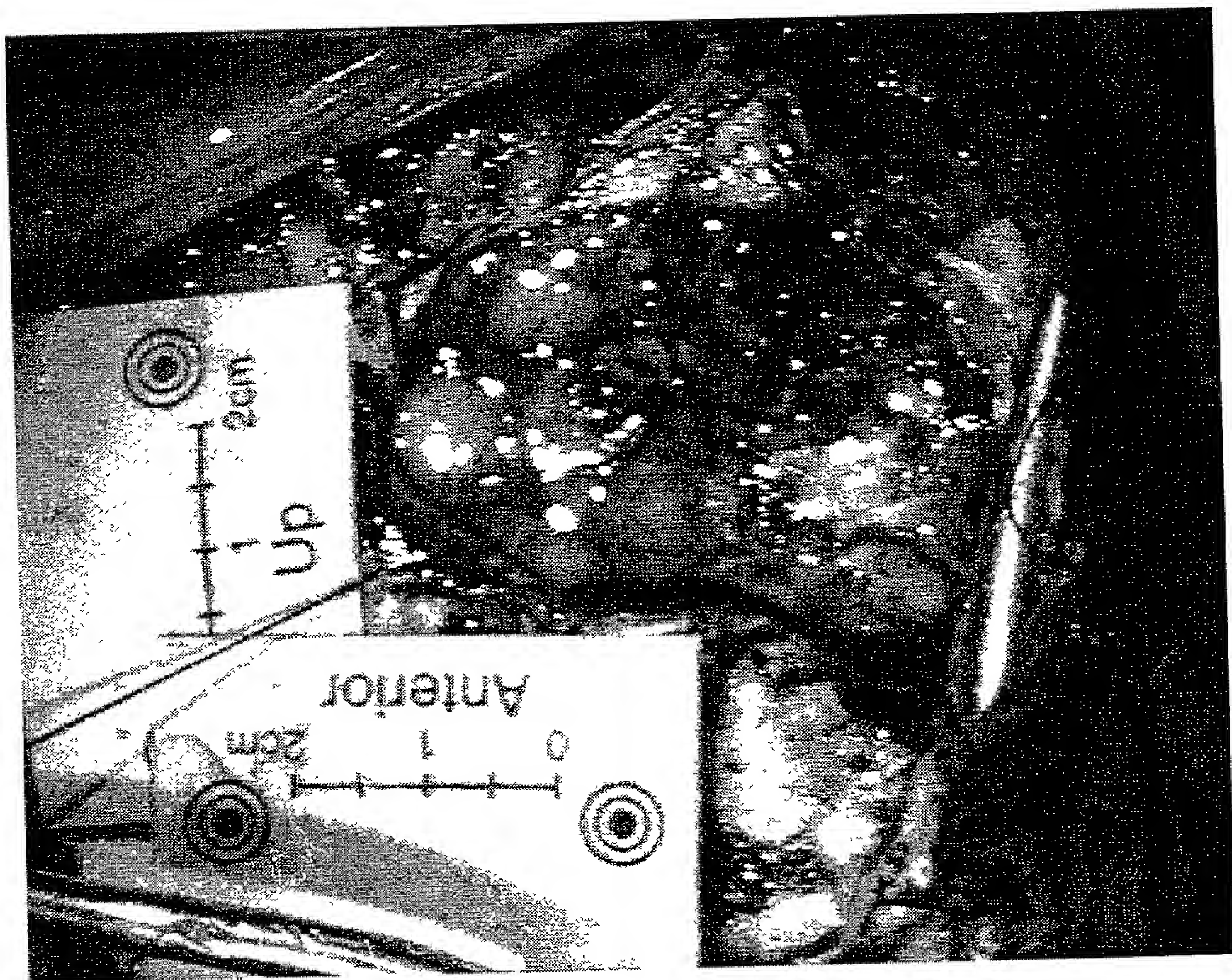

Fig. 50

Fig. 51a

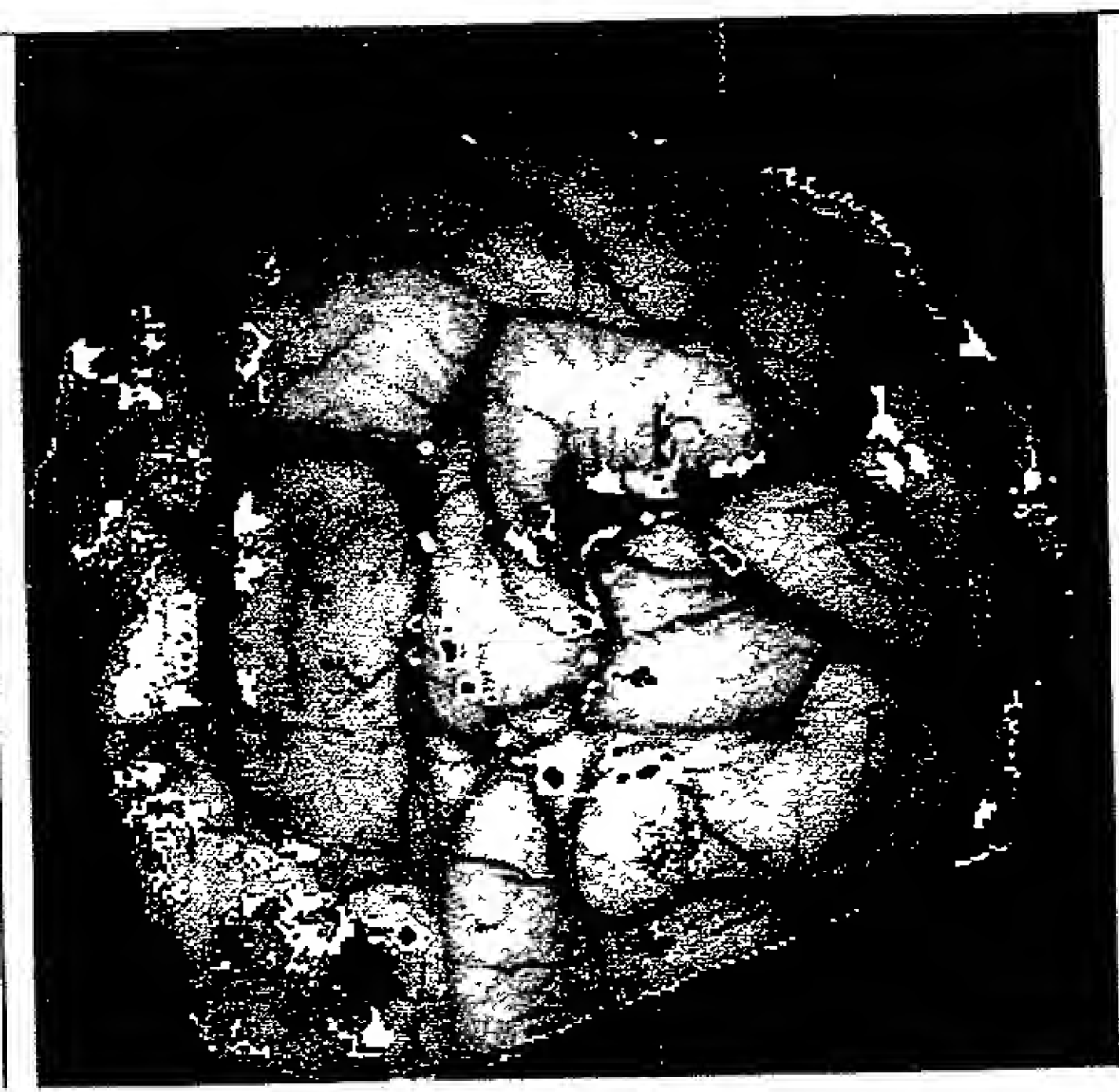

Fig. 51b

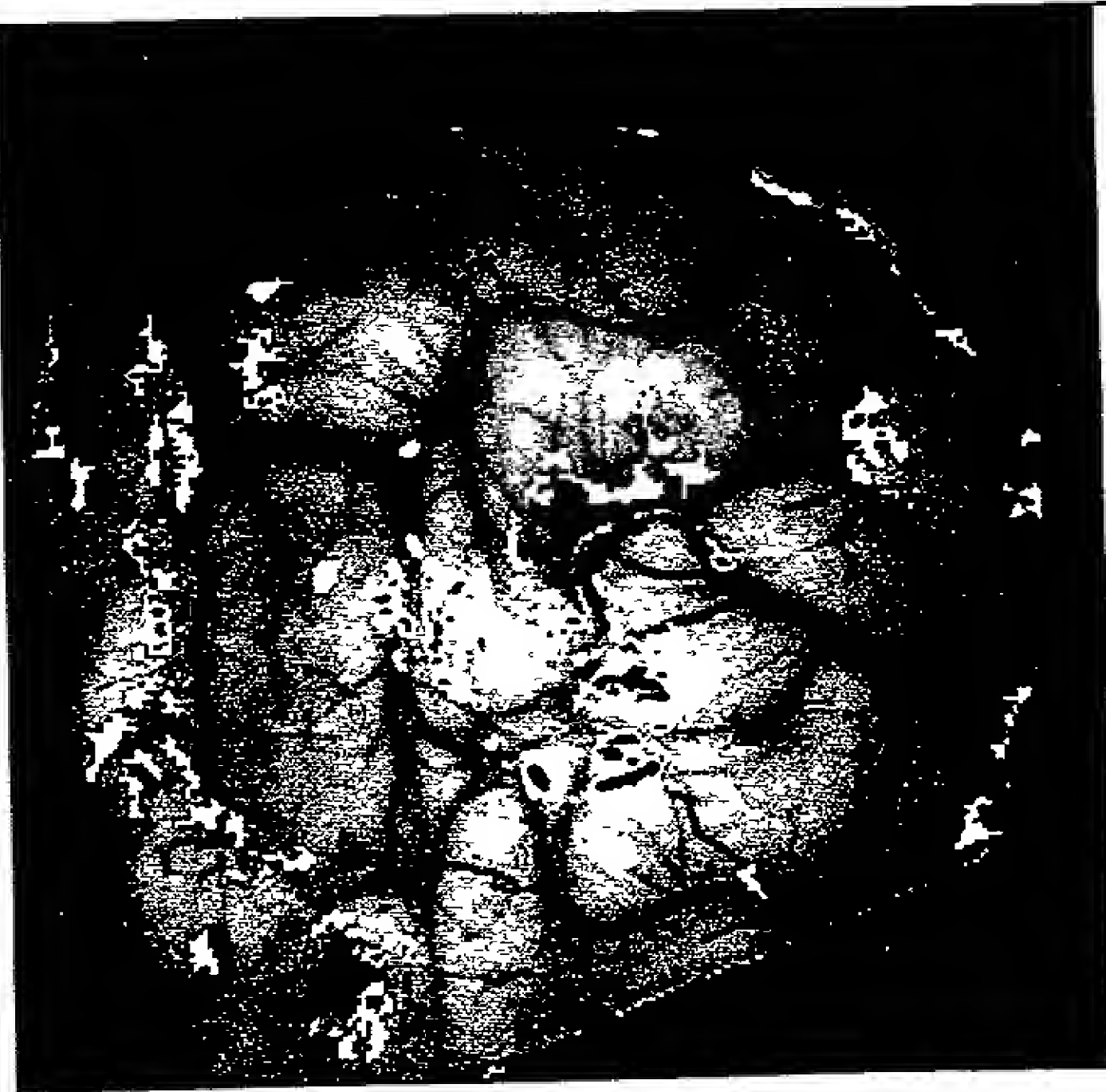

Fig. 51c

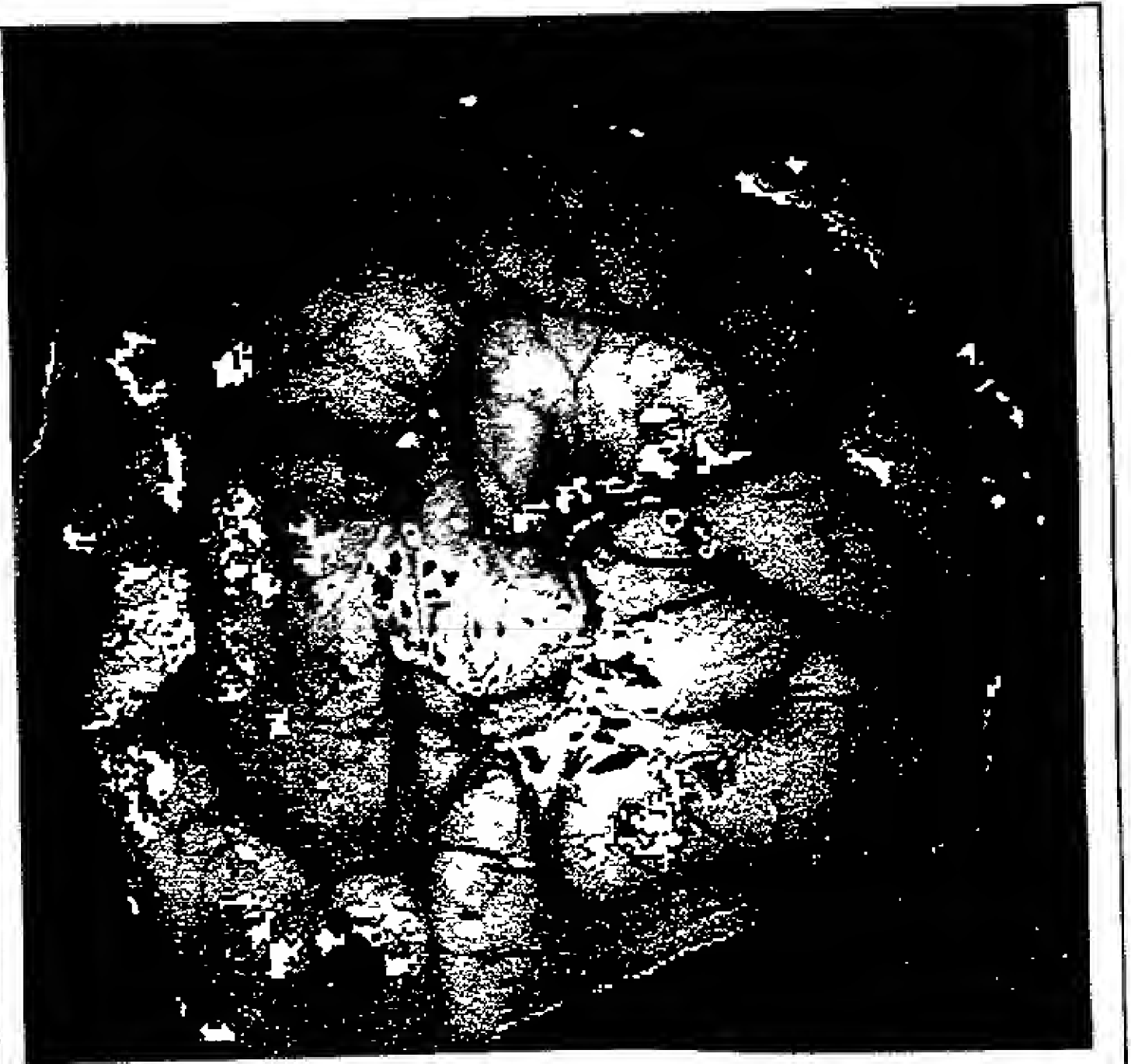

Fig. 51d



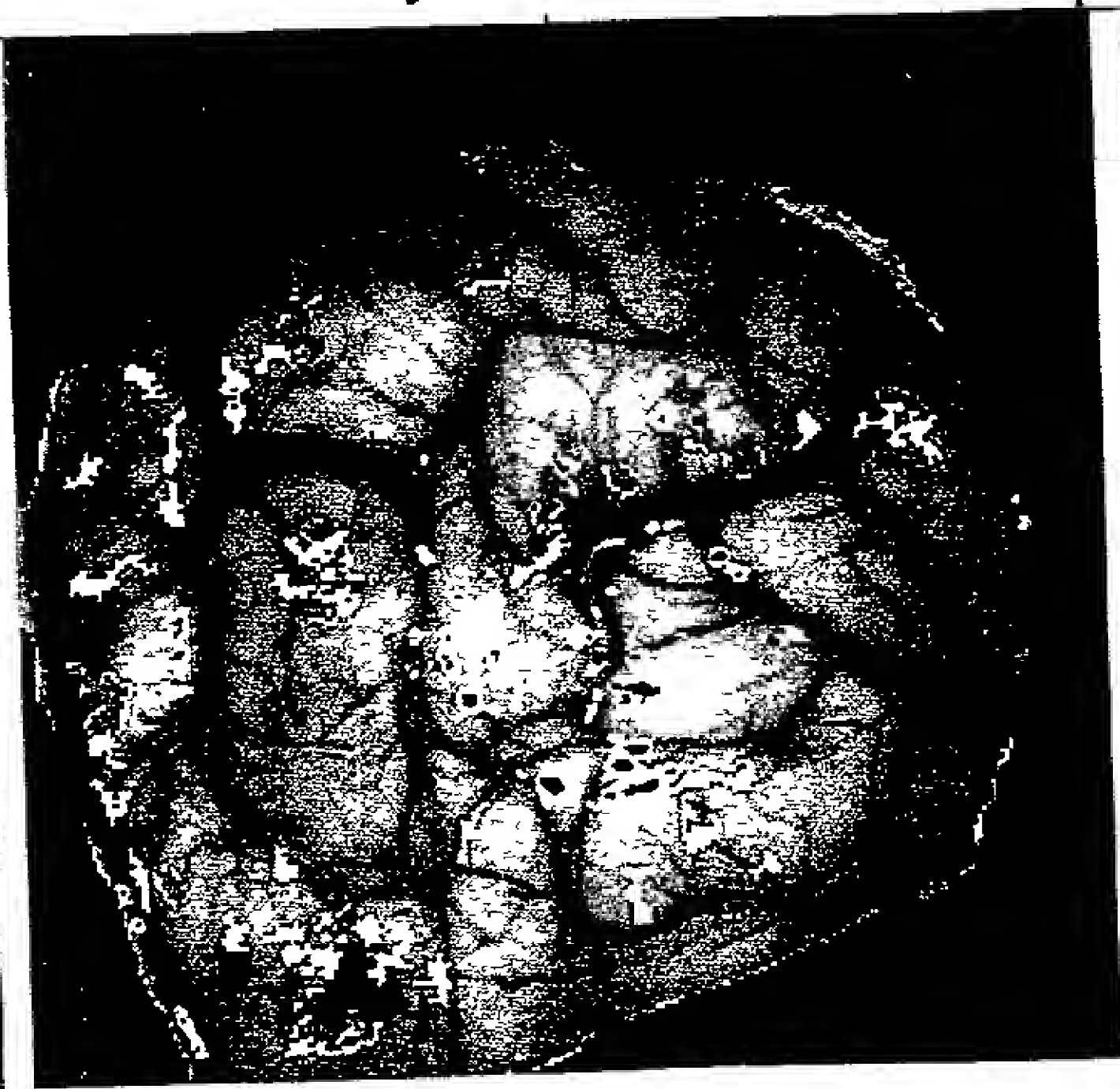

Fig. 51e

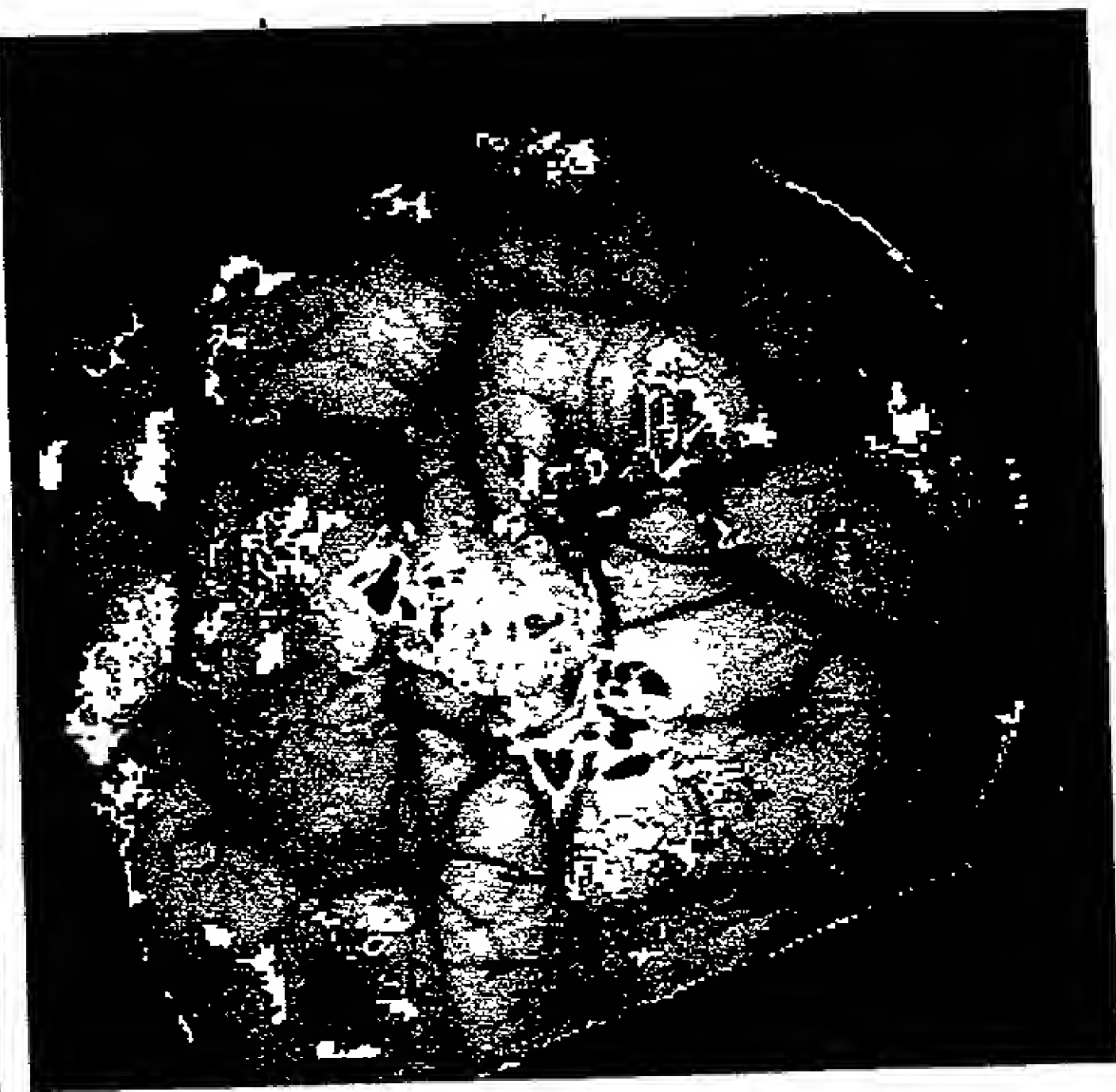

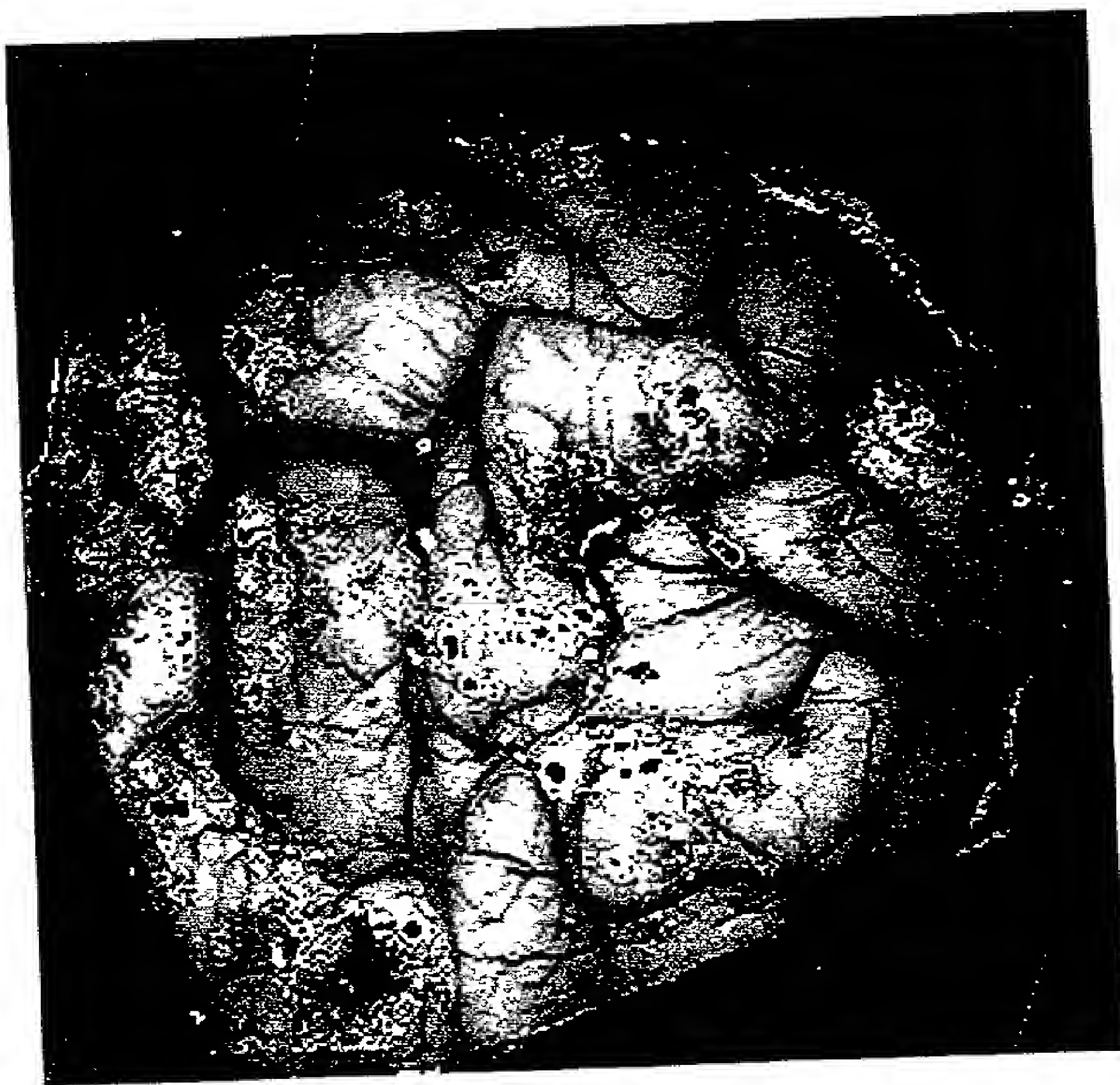

Fig. 52